

## PubMed

U.S. National Library of Medicine  
National Institutes of Health



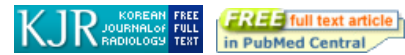

Display Settings:  Abstract

[Korean J Radiol.](#) 2010 Sep-Oct;11(5):566-70. Epub 2010 Aug 27.

# Gliosarcoma of the cerebellar hemisphere: a case report and review of the literature.

Moon SK, Kim EJ, Choi WS, Ryu CW, Park BJ, Lee J.

Department of Radiology, Kyung Hee University Medical Center, Seoul, Korea.

### Abstract

Gliosarcoma is a rare central nervous system tumor usually located in the supratentorial area. Here we report a rare case of a gliosarcoma that developed in the cerebellar hemisphere in a 70-year-old woman. Computed tomography (CT) and magnetic resonance imaging (MRI) of the brain revealed an infratentorial mass of which radiological features were similar to those of glioblastoma. The tumor was diagnosed by pathology as a gliosarcoma. Though rare, gliosarcoma should be considered in the differential diagnosis of infratentorial tumors with radiological features of glioblastoma or metastasis in elderly patients.

PMID: 20808702 [PubMed - in process]    PMCID: PMC2930167    [Free PMC Article](#)

Publication Types

[LinkOut - more resources](#)