

PubMed

U.S. National Library of Medicine
National Institutes of Health



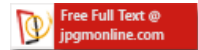

Display Settings: Abstract

[J Postgrad Med.](#) 2010 Apr-Jun;56(2):152-3.

Cerebellar glioblastoma presenting with clinical and imaging features of posterior circulation stroke.

Vermani N, Mann HS, Brar RS, Bagai M.

Department of Radiology, Fortis Hospital, Mohali, India.

PMID: 20622398 [PubMed - in process] **Free Article**

[LinkOut](#) - more resources