

EANO - EURACAN - SNO Guidelines on circumscribed astrocytic gliomas, glioneuronal, and neuronal tumors

Roberta Rudà, David Capper, Adam D. Waldman, Johan Pallud[✉], Giuseppe Minniti, Thomas J. Kaley, Eric Bouffet[✉], Ghazaleh Tabatabai, Eleonora Aronica, Asgeir S. Jakola, Stefan M. Pfister, David Schiff, Andrew B. Lassman, David A. Solomon, Riccardo Soffietti[✉], Michael Weller[✉], Matthias Preusser[✉], Ahmed Idbaih[✉], Patrick Y. Wen[†], and Martin J. van den Bent[†]

Department of Neurology, Castelfranco Veneto/Treviso Hospital and Division of Neuro-Oncology, Department of Neuroscience, University of Turin, Turin, Italy (R.R.); Department of Neuropathology, Charité Universitätsmedizin Berlin, Berlin and German Cancer Consortium (DKTK), Partner Site Berlin, German Cancer Research Center (DKFZ), Heidelberg, Germany (D.C.); Centre for Clinical Brain Sciences, University of Edinburgh, Edinburgh and Department of Brain Science, Imperial College London, United Kingdom (A.D.W.); Department of Neurosurgery, GHU-Paris Psychiatrie et Neurosciences, Hôpital Sainte Anne, Paris, France (J.P.); Radiation Oncology Unit, Department of Medicine, Surgery and Neurosciences, University of Siena, Siena, Italy and IRCCS Neuromed (IS), Italy (G.M.); Department of Neurology, Brain Tumor Service, Memorial Sloan Kettering Cancer Center, New York, US (TJK); Division of Paediatric Oncology, The Hospital for Sick Children, University of Toronto, Toronto, Canada (E.B.); Department of Neurology & Neurooncology, University of Tübingen, German Cancer Consortium (DKTK), DKFZ partner site Tübingen, Germany (G.T.); Department of (Neuro)Pathology, Amsterdam UMC, University of Amsterdam, Amsterdam Neuroscience, Amsterdam and Stichting Epilepsie Instellingen Nederland (SEIN), Heemstede, the Netherlands (E.A.); Department of Neurosurgery, Sahlgrenska University Hospital, Gothenburg, Sweden. Institute of Neuroscience and Physiology, Department of Clinical Neuroscience, Sahlgrenska Academy, Gothenburg, Sweden (A.S.J.); Hopp Children's Cancer Center Heidelberg (KiTZ), Division of Pediatric Neuro-oncology, German Cancer Research Center (DKFZ) and German Cancer Consortium (DKTK), and Department of Pediatric Oncology, Hematology and Immunology, University Hospital Heidelberg, Heidelberg, Germany. (S.M.P.); Department of Neurology, Division of Neuro-Oncology, University of Virginia, Charlottesville, US (D.S.); Division of Neuro-Oncology, Department of Neurology and the Herbert Irving Comprehensive Cancer Center, Columbia University Vagelos College of Physicians and Surgeons and New York-Presbyterian Hospital, New York, NY, US (A.B.L.); Department of Pathology, University of California, San Francisco, CA, US (D.A.S.); Division of Neuro-Oncology, Department of Neuroscience, University and City of Health and Science Hospital, Turin, Italy (R.S.); Department of Neurology, Clinical Neuroscience Center, University Hospital and University of Zurich, Zurich, Switzerland (M.W.); Department of Medicine I, Division of Oncology, Medical University of Vienna, Vienna, Austria (M.P.); Sorbonne Université, Inserm, CNRS, UMR S 1127, Institut du Cerveau et de la Moelle épinière, ICM, AP-HP, Hôpitaux Universitaires La Pitié Salpêtrière - Charles Foix, Service de Neurologie 2-Mazarin, Paris, France. (A.I.); Center for Neuro-Oncology, Dana-Farber/Brigham and Women's Cancer Center; Division of Neuro-Oncology, Department of Neurology, Brigham and Women's Hospital, and Harvard Medical School, Boston, MA, USA (P.Y.W.); Department of Neurology, Brain Tumor Center at Erasmus MC Cancer Institute, University Medical Center Rotterdam, Rotterdam, The Netherlands (M.J.V.D.B.).

Corresponding Author: Roberta Rudà, Department of Neurology, Castelfranco Veneto/Treviso Hospital and Division of Neuro-Oncology, Department of Neuroscience, University of Turin, Turin, Italy (rudarob@hotmail.com).

[†]Equal contribution.

Abstract

In the new WHO 2021 Classification of CNS Tumors the chapter “Circumscribed astrocytic gliomas, glioneuronal and neuronal tumors” encompasses several different rare tumor entities, which occur more frequently in children, adolescents, and young adults. The Task Force has reviewed the evidence of diagnostic and therapeutic interventions, which is low particularly for adult patients, and draw recommendations accordingly. Tumor diagnosis, based on WHO 2021, is primarily performed using conventional histological techniques; however, a molecular workup is important for differential diagnosis, in particular, DNA methylation profiling for the definitive classification of

histologically unresolved cases. Molecular factors are increasing of prognostic and predictive importance. MRI finding are non-specific, but for some tumors are characteristic and suggestive. Gross total resection, when feasible, is the most important treatment in terms of prolonging survival and achieving long-term seizure control. Conformal radiotherapy should be considered in grade 3 and incompletely resected grade 2 tumors. In recurrent tumors reoperation and radiotherapy, including stereotactic radiotherapy, can be useful. Targeted therapies may be used in selected patients: BRAF and MEK inhibitors in pilocytic astrocytomas, pleomorphic xanthoastrocytomas, and gangliogliomas when BRAF altered, and mTOR inhibitor everolimus in subependymal giant cells astrocytomas. Sequencing to identify molecular targets is advocated for diagnostic clarification and to direct potential targeted therapies.

Keywords

circumscribed astrocytic gliomas | glioneuronal tumors | guideline | neuronal tumors

According to the 2021 WHO Classification,¹ circumscribed astrocytic gliomas and glioneuronal and neuronal tumors comprise a heterogeneous group of rare tumors of the Central Nervous System (CNS). These tumors occur in children, adolescents, and young adults,² but some of them may be occasionally seen even in the elderly. A majority of tumors have an indolent course, with aggressive forms occurring only rarely.

Most of these tumors arise spontaneously. However, neurofibromatosis type 1 (NF1) and tuberous sclerosis (TS) are two distinct neurocutaneous syndromes associated with an increased risk for pediatric low-grade gliomas^{3–6}

The epidemiologic features of the different entities are reported in [Table 1](#).

Methods

The European Association of Neuro-Oncology (EANO), the Society for Neuro-Oncology (SNO), and the European Network for RARE CANcers (EURACAN) established a multidisciplinary Task Force to develop Guidelines on “Circumscribed astrocytic gliomas, glioneuronal and neuronal tumors.”

As for previous EANO Guidelines the Task Force reviewed the available English literature through March 2022, classified the scientific evidence into classes I–IV, and developed recommendations at levels A–C according to the European Federation of the Neurological Societies Guidelines.⁷ When sufficient evidence for recommendations was not available, the Task Force offered advice as a Good Practice Point.

Overall, the extensive heterogeneity and rarity of these tumors have precluded the possibility in the past to conduct well-powered clinical trials to generate evidence-based treatment recommendations for non-surgical modalities, and this is reflected in the General Recommendations drawn by this Task Force.

Clinical Features

Seizures are the main symptom of low-grade neuronal or glioneuronal tumors and occur in 80–100% of patients.^{8,9}

They may represent the unique symptom at onset,¹⁰ but also develop in the end-of-life phase in rare malignant tumors.¹¹

A number of tumors cause medically intractable seizures: in this regard, they have been denominated “long-term epilepsy-associated tumors.” (LEATs)¹²

Other tumors may present with focal neurological deficits, symptoms of raised intracranial pressure related to mass effect or cerebrospinal fluid (CSF) obstruction, or be incidental findings on brain imaging. Overall, there are no specific clinical features for particular tumor types, but rather the clinical presentation is related to the location within the CNS.

One particular, albeit rare, aspect of some pediatric low-grade gliomas (pLGGs) is their propensity to disseminate. Dissemination is more common in younger children and in patients with diencephalic tumors. Although dissemination is a sign of more aggressive behavior, this is not a manifestation of malignant transformation as unlike the adult counterparts they rarely transform.

The clinical features in the presentation of the different entities are reported in [Table 1](#).

Pathology and Molecular Markers

The tumors described in this guideline are based on the 2021 WHO Classification of Central Nervous System Tumors.¹ In comparison with the previous 2016 WHO Classification,¹³ some new entities (eg, high-grade astrocytoma with piloid features, diffuse glioneuronal tumor with oligodendroglioma-like features and nuclear clusters, myxoid glioneuronal tumor, and multinodular and vacuolating neuronal tumor) have been added, while others (in particular “anaplastic ganglioglioma”) have been abrogated.^{14–18} Tumor diagnosis for many of these lesions may still primarily be based on H&E stained sections and some additional techniques, including silver impregnation for reticulin fibers and Alcian blue for demonstration of mucoid changes. Many tumors of this spectrum have a mixed glial and neuronal differentiation and may thus to some extent express glial markers (typically GFAP) and neuronal markers (eg, synaptophysin) by immunohistochemistry.

Table 1 Epidemiology and clinical features

Tumor type	Estimated Incidence	Age	Sex	Location	Clinical presentation
PA	Common (5% PBT*)	All ages mostly 0–20 yrs	No predilection	Cerebellum (mostly in children) and cerebrum	Depending on location
HGAP	Rare	Mostly adults	No predilection	All sites, mostly cerebellum	Depending on location
PXA	Uncommon (< 0.3% PBT*)	Children/young adults	No predilection	Temporal	Seizures
SEGA**	Rare	Mostly 2nd decade	Slight male prevalence	Foramen of Monro	Intracranial hypertension, seizures
Chordoid glioma	Very rare	Mostly adults	Female prevalence	Anterior 3rd ventricle	Hydrocephalus, endocrinal abnormalities, visual field defects
Astroblastoma <i>MN1</i> -altered	Very rare	3 mos – 40 yrs	Female prevalence	Cerebral hemispheres	Seizures
Ganglioglioma	Uncommon (1% PBT*)	All ages mostly young adults	Slight male prevalence	Temporal, frontal, parietal	Seizures
Gangliocytoma***	No data	No data	No data	No data	No data
DIG/ DIA	Rare	1–2 years	Slight male prevalence	<1 lobe (frontal and parietal)	Megalocephaly, bulging tense fontanelles
DNT	Uncommon (0.033/100 000/y)	children and young adults	Slight male prevalence	Temporal	Seizures
DGONC	Very rare	9–12 years	No predilection	Cerebral hemispheres (cortical/subcortical)	Depending on location
PGNT	Rare	All ages mostly 2nd decade	No predilection	Frontal, temporal	Headache, seizures
RGNT	Rare	Young adults	Female prevalence	4th ventricle, cerebellum	Intracranial hypertension, cerebellar disturbances
Myxoid glioneuronal tumor	Rare	Mostly 2nd–3rd decade	No predilection	Septal nuclei, septum pellucidum, corpus callosum	Headache, seizures, behavioral disturbances
DLGNT	Rare	Mostly children and adolescents	Slight male prevalence	Basal leptomeninges	Intracranial hypertension, hydrocephalus
MVNT	Very rare	Mostly adults	Slight male prevalence	Temporal, parietal	Seizures
Dysplastic cerebellar gangliocytoma	Rare	Mostly 3rd–4th decade	No predilection	Cerebellar hemispheres	Cerebellar disturbances, intracranial hypertension
Central Neurocytoma	Uncommon (0.1–0.5% PBT*)	All ages mostly 2nd or 3rd decade	No predilection	Lateral ventricles and septum pellucidum	Intracranial hypertension
Extraventricular Neurocytoma	Very rare	Mostly 3rd and 4th decade	No predilection	Frontal, cerebellum	Seizures, headache, focal neurological symptoms
Cerebellar liponeurocytoma	Very rare	Adults	No predilection	Cerebellum	Cerebellar disturbances

*Primary brain tumors.

**Most cases associated with tuberous sclerosis.

***Generally combined with ganglioglioma.

For some tumors the differentiation is mostly glial (eg, pilocytic astrocytoma, pleomorphic xanthoastrocytoma), for others mostly neuronal (eg, central neurocytoma, gangliocytoma), and for many others mixed (eg, ganglioglioma, dysembryoplastic neuroepithelial tumor,

subependymal giant cell astrocytoma, diffuse leptomeningeal glioneuronal tumor). Molecular workup is further important to exclude other types of brain tumors that may mimic tumors of the above spectrum (in particular *IDH1* or *IDH2* mutations for exclusion of IDH-mutant diffuse

gliomas and histone H3 K27M mutation for exclusion of diffuse midline glioma, H3 K27-altered), but also to identify potential therapeutic vulnerabilities for targeted therapies and predictive as well as prognostic biomarkers. A summary of the essential diagnostic criteria for the tumors covered in this guideline is presented in Table 2.

Pilocytic astrocytoma (PA) often demonstrates a variable pattern of compact and loosely textured regions (so-called “biphasic pattern”), a varying fractions of bipolar cells with hair-like (so-called “pilocytic”) processes, as well as structures, appearing densely eosinophilic on H&E staining either in the form of fibers (so-called “Rosenthal fibers”) or as eosinophilic granular bodies. Proliferation is typically low but may be substantially higher in children. A solitary mitogen-activated protein kinase (MAPK) pathway alteration (most frequently *KIAA1549-BRAF* fusion) is typically found.¹⁹ ATRX expression is typically retained, whereas its loss should prompt consideration of the newly described class of high-grade astrocytoma with piloid features.¹⁵

High-grade astrocytoma with piloid features (HGAP) often shows non-distinct high-grade piloid or glioblastoma-like histological features.¹⁵ Alterations of MAPK pathway genes are frequently observed in combination with homozygous *CDKN2A/B* deletion and/or loss of nuclear ATRX expression. The tumors are defined by a specific DNA methylation profile and currently, DNA methylation profiling is required for the diagnosis. A number of these tumors have lower-grade precursor lesions sometimes dating back many years.

Pleomorphic xanthoastrocytoma (PXA) is a tumor with a wide range of morphology spanning from tumors with prominent pleomorphism and sometimes bizarre cells with multiple nucleoli to more monomorphous and spindle cell-dominated tumors. Intercellular reticulin fiber deposition may be prominent, and many tumors harbor numerous eosinophilic granular bodies. Two WHO grades (CNS WHO 2 or 3) are assigned based on a mitotic count of more than 5 mitoses per 10 microscopic high power fields. However, their prognostic value is the subject to debate. *BRAFV600E* mutation can be detected in up to 70% of tumors, combined with *CDKN2A* homozygous deletion in greater than 90%.²⁰

Subependymal giant cell astrocytoma (SEGA) is typically a moderately cellular tumor dominated by polygonal or gemistocytic cells with glassy cytoplasm. Occasional cells may be smaller and more spindle cell-like or much larger with ganglionic-like appearance. Proliferation is typically low.²¹ Markers typically positive in SEGA are phosphorylated S6 protein (pS6) consistent with mTOR pathway activation.^{22,23} SEGA is strongly associated with tuberous sclerosis due to germline mutations in either *TSC1* or *TSC2* genes.²⁴

Chordoid glioma is a well-circumscribed glial neoplasm arising in the anterior third ventricle often composed of cords or clusters of epithelioid cells surrounded by a mucinous stroma and sometimes dense lymphocytic infiltrate. These tumors often express TTF1. Genetically they exhibit a recurrent p.D463H missense mutation in the *PRKCA* gene.²⁵

Astroblastoma, MN1-altered is a circumscribed glial neoplasm with structural rearrangements of the

MN1 gene, most often in the form of a fusion with *BEND2*. Histologically, the tumors often show variable pseudopapillary growth and astroblastic perivascular pseudorosettes as well as pronounced pericellular or perivascular hyalinization. They need to be molecularly confirmed per the 2021 WHO Classification guidelines, as this provides distinction from other tumor entities that can occasionally demonstrate astroblastoma-like rosettes. Tumors with fusions between *MN1* and *PATZ1* form a distinct group and should not be confused with Astroblastoma.²⁶

Ganglioglioma is a tumor composed of both neoplastic ganglion and glial cells in varying proportions.²⁷ The tumor cells are a typically intermixed and eosinophilic granular bodies and perivascular lymphocytic infiltrates are common features. The neoplastic ganglion cells typically express synaptophysin, and the neoplastic glial cells typically GFAP. Expression of CD34 by ramified cells, either within the tumor or in the adjacent cortex, is a recurrent finding.²⁸ The *BRAFV600E* mutation constitutes the most common mutation in gangliogliomas, found in ~20-60% of tumors, with alternative *BRAF* mutations and fusions, *KRAS* mutations, *NF1* mutations, and *RAF1* fusions arising in smaller subsets.²⁹⁻³¹ Molecular alterations associated with diffuse gliomas, such as mutations/aberrations in *IDH1/2*, *TP53*, and *EGFR* exclude the diagnosis of ganglioglioma.

Ganglioglioma is defined as a CNS WHO grade 1 tumor by 2021 WHO Classification, while the previous 2016 WHO Classification included an anaplastic variant for those tumors with features such as high mitotic activity and/or microvascular proliferation and/or necrosis, often associated with an aggressive clinical behavior. However, most cases of “anaplastic ganglioglioma” from the previous series lacked molecular analyses to exclude other high-grade gliomas subtypes: in this regard, the 2021 WHO Classification states that “further studies are needed to confirm the existence of anaplastic ganglioglioma”.

Gangliocytoma is a neuroepithelial tumor composed of a pure population of neoplastic mature ganglion cells, and may harbor molecular alterations involving components of the RAS/MAPK signaling pathway.

Desmoplastic infantile ganglioglioma/desmoplastic infantile astrocytoma (DIG/DIA) are benign neoplasms, that may either present as astrocytic neoplasms or more frequently as mixed astrocytic and neuronal neoplasms with a prominent desmoplastic stroma. A genetic alteration activating the MAPK pathway (often *BRAF* variants or rearrangements other than the canonical p.V600E mutation) is typically present as the solitary oncogenic event.³²

Dysembryoplastic neuroepithelial tumor (DNT) shows a multinodular intracortical growth and columns of small oligodendroglia-like cells surrounding axon bundles (so-called “glioneuronal element”). Between these structures a mucoid, alcianophilic matrix may be evident with entrapped normal appearing neurons (so-called “floating neurons”). Proliferation is usually very low. Currently, two major forms of DNT are established (the simple and the complex form). Further forms may exist but are still a matter of debate. They frequently harbor *FGFR1* kinase domain tandem duplication or hotspot missense mutations at codons p.N546 or p.K656.³³

Table 2 Diagnostic recommendations for pathological diagnosis

Tumor type	CNSWHO grade	Essential diagnostic criteria
PA	1	Classic PA histology or a piloid astrocytic neoplasm with a solitary MAPK alteration (eg <i>KIAA1549-BRAF</i> fusion).
HGAP	not assigned	Astrocytic glioma with DNA methylation profile of HGAP
PXA	2 or 3	Astrocytic glioma with pleomorphic tumour cells, including large multinucleated cells, spindle cells, xanthomatous cells, and eosinophilic granular bodies. The presence of a <i>BRAFV600E</i> mutation (or other MAPK alteration), combined with homozygous deletion of <i>CDKN2A/B</i> is typical but not essential for diagnosis. For unresolved lesions, demonstration of typical DNA methylation profile may be helpful.
SEGA	1	Characteristic SEGAs histology and expression of glial markers and variable expression of neuronal markers. Presence of <i>TSC1/TSC2</i> mutation or a DNA methylation profile of SEGAs is typical but not essential for diagnosis.
Chordoid glioma	2	Glial tumor with chordoid histology located in the third ventricle. The presence of <i>PRKCA</i> p.D463H mutation or DNA methylation profile of chordoid glioma is typical but not essential for diagnosis.
Astroblastoma, <i>MN1</i> -altered	not assigned	Glial neoplasm with astroblastic perivascular pseudorosettes and <i>MN1</i> alteration. For unresolved lesions demonstration of typical DNA methylation profile.
Ganglioglioma	1	Low-grade CNS tumor with the combination of the neoplastic ganglion and glial cells. For unresolved lesions presence of <i>BRAFV600E</i> mutation (or other MAPK alteration) or a demonstration of a typical DNA methylation profile.
Gangliocytoma	1	Irregular groups of large, mature ganglion cells within usually normal appearing neuropil.
DIG/DIA	1	Astrocytic (DIA) or astrocytic and neuronal (DIG) neuroepithelial tumor with a dominant desmoplastic leptomeningeal component. For unresolved lesions presence of <i>BRAF/RAF1</i> mutation or fusion without concomitant <i>CDKN2A/B</i> homozygous deletion or demonstration of typical DNA methylation profile.
DNT	1	Cortical glioneuronal tumour with a specific glioneuronal element. For unresolved lesions presence of a <i>FGFR1</i> gene alteration or demonstration of typical DNA methylation profile.
DGONC	Not assigned	Neuroepithelial tumor is composed of oligodendroglioma-like cells forming occasional clusters and expressing OLIG2 and synaptophysin but lacking GFAP expression. Additionally demonstration of atypical DNA methylation profile
PGNT	1	Biphasic neuroepithelial tumor with pseudopapillary glial structures and neuronal component and presence of a <i>PRKCA</i> gene fusion. For unresolved lesions demonstration of typical DNA methylation profile.
RGNT	1	Biphasic neuroepithelial tumor with neurocytic and glial component and rosette-like structures and/or perivascular pseudorosettes with synaptophysin expression. For unresolved lesions demonstration of typical DNA methylation profile.
Myxoid glioneuronal tumor	1	Neuroepithelial tumor located in septum pellucidum, corpus callosum, or periventricular regions composed of oligodendrocyte-like tumor cells surrounded by myxoid stroma. Demonstration of a <i>PDGFRA</i> p.K385L/dinucleotide mutation and a typical DNA methylation profile are desirable but not essential for diagnosis.
DLGNT	Not assigned but likely either 2 or 3	Neuroepithelial tumor with oligodendroglioma-like morphology and OLIG2 and synaptophysin expression harboring a combined chromosome 1p deletion and a MAPK pathway alteration (typically <i>KIAA1549-BRAF</i> fusion). For unresolved lesions demonstration of typical DNA methylation profile.
MVNT	1	Mitotically inactive multinodular neuroepithelial tumor composed of neuronal tumor cells with either tumor cell or matrix vacuolation. The tumors show MAPK pathway-activating abnormalities but the demonstration is not essential for diagnosis.
Dysplastic cerebellar gangliocytoma	1	Neuroepithelial tumor is composed of densely packed ganglionic cells of various sizes surrounded by often normal appearing neuropil with enlargement of cerebellar folia. <i>PTEN</i> mutations or deletions are typical but demonstration is not essential for diagnosis.
Central neurocytoma	2	Neuroepithelial tumor is composed of monomorphic oligodendroglioma-like cells with synaptophysin expression and intraventricular localization. For unresolved lesions demonstration of typical DNA methylation profile.

Table 2 Continued

Tumor type	CNSWHO grade	Essential diagnostic criteria
Extraventricular neurocytoma	2	IDH wild-type extraventricular neuroepithelial tumor composed of neurocytic cells with synaptophysin expression. For unresolved lesions demonstration of typical DNA methylation profile. <i>FGFR1</i> alterations (mostly <i>FGFR1-TACC3</i> fusions) are typical but the demonstration is not essential for diagnosis.
Cerebellar liponeurocytoma	2	A neuroepithelial tumor is composed of oligodendroglioma-like cells with focal lipoma-like changes, synaptophysin expression, and cerebellar localization. For unresolved lesions demonstration of typical DNA methylation profile.

Diffuse glioneuronal tumor with oligodendroglioma-like features and nuclear clusters (DGONC) is a provisional WHO tumor type composed of neuroepithelial cells often presenting with perinuclear halos (ie, “oligodendroglioma-like”), that occasionally demonstrates focal grouping of nuclei (“clusters”). The tumors frequently harbor monosomy of chromosome 14 and currently, DNA methylation profiling is required for diagnosis.^{17,18}

Papillary glioneuronal tumor (PGNT) is a tumor with the formation of pseudopapillary glial structures and interpapillary neuronal components. Gene-fusions of *PRKCA* (mostly *SLC44A1-PRKCA* fusion) are a molecular hallmark of these benign neoplasms.³⁴

Rosette-forming glioneuronal tumor (RGNT) histologically represents a biphasic tumor composed of rosette-forming uniform neurocytes with adjacent glial areas often histologically reminiscent of pilocytic astrocytoma. *FGFR1* kinase domain hotspot missense mutations (either at p.N546 or p.K656) are highly characteristic for these benign neoplasms, occurring in conjunction with either *PIK3CA* or *PIK3R1* mutations, frequently with accompanying *NF1* or *PTPN11* mutations.^{35,36}

Myxoid glioneuronal tumor histologically features a monomorphic oligodendrocyte-like tumor cell population embedded in a prominent myxoid stroma and often admixed “floating” neurons. A dinucleotide mutation at codon p.K385 in the *PDGFRA* gene is a hallmark for these benign tumors often located in the septum pellucidum or periventricular white matter of the lateral ventricles.^{16,36}

Diffuse leptomeningeal glioneuronal tumor (DLGNT) is composed of diffusely infiltrating oligodendrocyte-like cells and an additional variable neuronal component. The tumors involve the leptomeninges and are frequently initially present spinally. So far, all reported cases harbor a chromosome 1p deletion and many show evidence for an additional activating MAPK pathway alteration, most commonly *KIAA1549-BRAF* fusion.

Multinodular and vacuolating neuronal tumor (MVNT) is characterized by monomorphous neuronal elements in discrete nodules. MVNT harbor molecular alterations in the RAS/MAPK pathway, most commonly as *MAP2K1* exon 2 mutations.³⁷

Dysplastic cerebellar gangliocytoma (*Lhermitte-Duclos disease*) histologically presents with a thickening of the cerebellar folia by a population of densely packed dysplastic ganglion cells. Proliferation is typically very low and it has been discussed that these lesions are rather hamartomatous than neoplastic in nature. An association with Cowden syndrome is described, most often presenting with germline mutations in *PTEN*.³⁸

Central neurocytoma is a typically monomorphous tumor composed of relatively uniform round cells (so-called “neurocytes”) with the occasional formation of cell-free neuropil regions (so-called “neuropil-like islands”). Tumor cells typically express neuronal markers (NeuN, synaptophysin) but staining intensity may be variable. Proliferation is usually low and is likely a prognostic factor for central neurocytoma, but the exact cutoff for prognostication has not been established.

Extraventricular neurocytoma is a neuroepithelial tumor with histological characteristics resembling central neurocytoma. Compared to central neurocytomas,

extraventricular neurocytomas presents a higher degree of ganglionic differentiation and more frequent glial differentiation. They frequently harbor *FGFR1-TACC1* fusions.³⁹

Cerebellar liponeurocytoma shows a prominent neuronal or neurocytic differentiation and may have areas with more glial differentiation. In addition, these tumors often have focal or widespread lipomatous changes. A driving genetic event has not yet been identified but the tumors show a characteristic DNA methylation profile.⁴⁰

For HGAP, astroblastoma, DGONC, PGNT, and DLGNT, detection of defining molecular alterations has become essential for diagnosis in the 2021 WHO Classification. For many others, the detection of specific molecular alterations is considered desirable, especially because of the emergence of new treatment options but in histologically typical cases the diagnosis may still be made by histology alone (Table 2).

DNA methylation-based tumor classification is recommended for the clarification of histologically unresolved cases for many tumor types of this spectrum.^{40,41} Furthermore, DNA methylation profiling may be useful to select and streamline specific ancillary molecular testing.⁴² However, this technology is not yet widely available (Figure 1).

Neuroimaging

The imaging features have recently been reviewed^{43,44} and are summarized in Table 3.

Because of the uncommon nature of these tumors, retrospective and limited case series are available.

Although imaging with computer tomography (CT) may play a role in initial detection and is sensitive to calcification and acute hemorrhage, magnetic resonance imaging (MRI) is the mainstay for the evaluation of these lesions. MRI plays a key role in initial diagnosis, therapeutic decision-making, neurosurgical and radiotherapy planning, and surveillance.

No specific imaging guidelines related to these tumor groups have been developed; however, the adoption of generic standardized brain tumor MRI protocols⁴⁵ is a pragmatic and important step toward improving comparability across centers, and should ideally include susceptibility sensitive MR sequences to detect calcification.

Response evaluation to treatments is becoming of increased importance, especially with the use of targeted agents; however, the rarity of these tumors has precluded dedicated studies thus far.

Most of these entities present heterogeneous components on MRI with the coexistence of non-enhancing and mild or nodular enhancing portions. In the absence of validated criteria, RANO criteria for adult low-grade gliomas⁴⁶ and RANO criteria for high⁴⁷ and low⁴⁸ grade pediatric gliomas are seen to apply to most common tumor entities, such as pilocytic astrocytomas, pleomorphic xanthoastrocytomas, gangliogliomas or central neurocytomas. All these criteria are based on bidirectional (2D) measurements on a single MRI slice, but the future volumetric measurements (3D) could allow a more accurate evaluation of these tumors under treatment.^{49,50}

Clinical factors, such as seizure control (ganglioglioma, PXA, SEGA, etc.) or visual function (optic pathways glioma) should be considered in association with neuroimaging to evaluate response to treatments.

There are also limited data to inform the frequency of imaging surveillance, as highlighted in a systematic review of paediatric and young adult populations,⁵¹ and strategies tailored to specific tumor types based on their known characteristics have been proposed.⁵²

Advanced or emerging quantitative imaging methods, such as spectroscopy and perfusion imaging, may provide useful adjuncts to routine structural sequences in individual instances, although imaging signatures lack specificity, and clinical utility has not been established to date in this tumor group.

Functional MRI (fMRI) and diffuse tensor imaging (DTI) tractographic methods also offer the potential for identifying functionally eloquent cortex and fiber tracts for optimum safe resection, while intraoperative imaging is useful to account for brain shift during surgery; however, evidence for an impact on outcome is limited.⁵³

Further prospective studies are required to establish the added value of advanced and intraoperative imaging techniques for stratification, surgical planning, and surveillance.

In general imaging features may be non-specific and overlap with those of diffuse gliomas and other aggressive cerebral neoplasms; however, some are quite characteristic and highly suggestive.

Neuroimaging Findings in Specific Entities

PA is often characterized by a cystic lesion with an enhancing mural nodule (Figure 2A) and most frequently occurs in the cerebellum in children, but in adults is equally common in the supratentorial compartment. Tumors involving the optic pathways are often associated with neurofibromatosis type 1 (NF1) and may be seen as fusiform enhancing masses. PA involving the brainstem is typically exophytic, and extends into the fourth ventricle.

HGAP is a Solid Tumor with Variable Contrast Enhancement and Edema

PXA commonly shows features seen in some high-grade diffuse gliomas, such as large cystic components, strong enhancement, and perilesional edema (Figure 2B).

SEGA is rarely seen outside the context of Tuberous Sclerosis Complex (TSC)⁵⁴: the pathognomonic imaging features are related to the location adjacent to the foramina of Monro (Figure 2C).

Choroid glioma is almost exclusively in the anterior part of the third ventricle. On MRI the tumor is usually well-demarcated, solid with a variable cystic component and a homogeneous enhancement.

Astroblastoma, MN1-altered is a well-demarcated, solid/cystic mass with heterogeneous contrast enhancement.

Ganglioglioma (Figure 2D) and gangliocytoma are the most common low-grade epilepsy-associated tumors (LEAT) and MRI appearances are variable.

Table 3 Common neuroimaging features.

Tumor type	Morphology	Enhancement	Edema/mass effect
PA	Solid/cystic or cystic with nodule Exophytic from brainstem	Avid enhancement of nodular/solid components	May be marked
HGAP	Solid mass	Sometimes ring-enhancement	Present
PXA	Cystic cortical tumors adjacent to peripheral leptomeninges May have a reactive dural tail	Avid nodule ± dural tail	Present
SEGA	T1w hypointense, T2w hyperintense	Heterogeneous	Localized. May cause ventricular obstruction
Chordoid glioma	Circumscribed ovoid or multi-lobulated mass	Homogeneous	Present
Astroblastoma <i>MN1</i> -altered	Well-demarcated, solid cystic mass	Heterogeneous	Present
Ganglioglioma	Variable and non-specific Calcification in approx. 50%	Enhancing mural nodule Solid mass variable enhancement	Minimal/moderate
Gangliocytoma	Solid hypointense mass on T1w and hyperintense on T2w	Enhancing mural nodule Solid mass variable enhancement	Minimal/moderate
DIG/DIA	Large cystic lesion with superficial solid portion	Present	Mild
DNT	Variable phenotype. <i>Type 1</i> : well-delineated hypointense cyst or polycystic lesion on T1w; <i>type 2</i> : nodular with mixed signal intensity and <i>type 3</i> : iso- or hypointense on T1w Elevated Apparent Diffusion Coefficient (ADC) Calcification in approx. 20% Margin hyperintense on T2w FLAIR	20%, nodular or ring-like	Usually absent
DGONC	hyperintense on T2-FLAIR	Minimal	Absent
PGNT	Cystic lesion with an enhancing mural nodule Mixed cystic and solid or cyst with discrete mural nodule Calcification common. Hemorrhage in 10%	Avid enhancement in the solid component	Minimal edema
RGNT	Well-circumscribed hypointense on T1w. Hyperintense on T2w “Green bell pepper sign” Mixed cystic and solid or cyst with a mural nodule Calcification common. Hemorrhage in 10%	Variable	Mass effect causing ataxia and nystagmus
Myxoid glioneuronal tumor	Circumscribed	Absent	Sometimes hydrocephalus
DLGNT	Diffuse leptomeningeal infiltration Subpial cysts or pseudocysts	Leptomeningeal, irregular	May cause CSF flow obstruction.
MVNT	Juxtacortical cluster of tiny, well-defined, round or oval T2-w hyperintense nodules without mass effect. Relatively hyperintense on T2-w FLAIR. Highly characteristic appearance	Absent	Absent
Dysplastic cerebellar gangliocytoma	Alternating hypo- and hyperintense striations on T1w and T2w images. “tiger striped”/“corduroy” folial pattern Highly characteristic/pathognomonic	Absent, but venous signal in folia may be seen	Present. May cause 4th ventricular obstruction.

Table 3 Continued

Tumor type	Morphology	Enhancement	Edema/mass effect
Central Neurocytoma	Well circumscribed mass Isointense in T1w and hyperintense on T2w "Soap-bubble" appearance Calcification 50% Vascular flow voids variable low ADC	Variable and typically heterogeneous	Frequently cause ventricular obstruction
Extraventricular Neurocytoma	Well defined T1w hypointense, T2w hyperintense May involve cortex	Variable heterogeneous	Mass effect
Cerebellar Liponeurocytoma	Well-defined T1w hypointense and T2w hyperintense. Foci of T1w hyperintensity due to lipid components	Heterogeneous	Mass effect leads to cerebellar symptoms/CSF obstruction

DIG/DIA is a large cystic lesion with a solid superficial portion and edema.

DNT is the second most common LEAT. These tumors are cortically-based (Figure 2E) and variable in imaging appearance but often show a wedge-shaped morphology extending to the cortex. There is also a growing appreciation of diffuse glioneuronal tumor variants, that lack hallmark features of typical DNT or ganglioglioma, and encompass a spectrum of complex DNTs.⁵⁵

DGONC is a solid tumor with minimal contrast enhancement and absent edema.

PGNT appears morphologically similar to ganglioglioma on MRI, although has a predilection for deeper temporal structures while ganglioglioma tends to be more cortically based.

RGNT typically involves the 4th ventricle, midbrain, cerebellar vermis, and cerebral aqueduct, although may also be found in cerebellar hemispheres, pineal region, lateral and third ventricles, and hypothalamus.

MGT is a circumscribed tumor without contrast enhancement.

DLGNT involves the surface of the cerebellum, brainstem, and basal cisterns and causes hydrocephalus due to impairment of CSF flow. These tumors may be radiologically mistaken for tuberculous, carcinomatous, or lipomatous meningitis.

MVNT is characterized by juxtacortical multiple nodules without contrast enhancement or edema.

Dysplastic cerebellar gangliocytoma (Lhermitte-Duclos disease) frequently has a pathognomonic MRI appearance, corresponding to the preserved architecture of underlying cerebella folia.

Central neurocytoma typically presents with mass effect and ventricular obstruction (Figure 2F).

Extraventricular neurocytoma (EVN) shows the same characteristics as central neurocytoma (Figure 2G) and may pose MRI problems of differential diagnosis with oligodendroglioma or ganglioglioma.

Cerebellar liponeurocytoma is usually within the posterior fossa, although can occasionally be supratentorial. They variably present focal areas of the lipid-related signal.

For the new tumor class of HGAP neuroimaging has only been presented for single cases.⁵⁶ The tumors typically present hypo- to isointense on T1-weighted images and hyperintense on T2-weighted MRI images and show heterogeneous contrast enhancement.

Surgery

Surgery is a cornerstone in the management of tumors in children and adults for both symptom and tumor control purposes. Indications for surgery may be epileptic seizures, hydrocephalus, raised intracranial pressure, and/or neurological and neurocognitive deficits. Radiologically demonstrated tumor growth, even if asymptomatic, may also be considered an indication for surgery. In many instances, the treatment goal is not strictly oncological since lesions often are indolent, but present with seizures or focal neurological symptoms

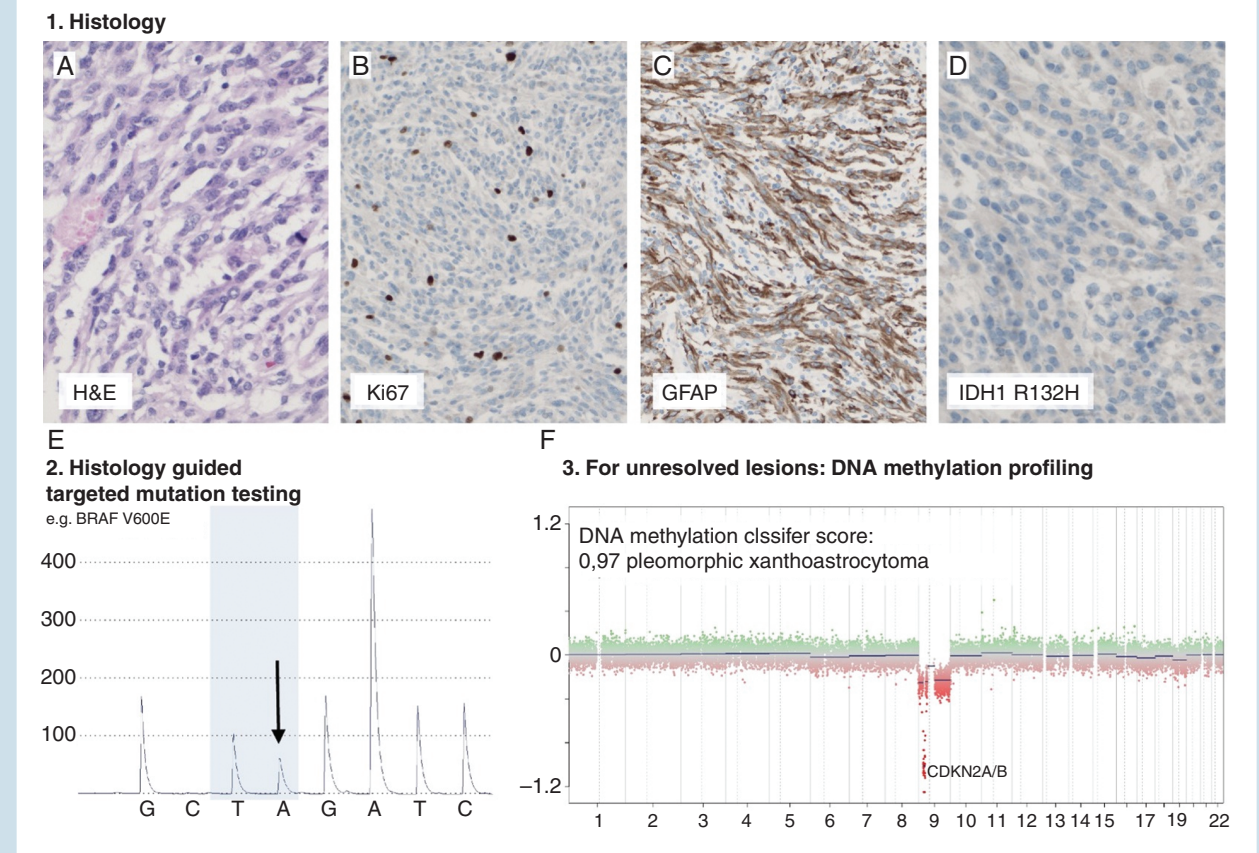

Fig. 1 Suggested pathological processing of tumors of circumscribed astrocytic gliomas, glioneuronal and neuronal tumors. Diagnostic workup typically starts with histological evaluation of an H&E slide (example of a PXA, (a)), followed by immunohistochemical analyses of proliferation markers (b), differentiation markers (eg, GFAP; c) and mutation specific immunohistochemistry (e.g. IDH1 R132H; d). For many tumor types the histological evaluation will guide further molecular testing that may either be desirable or essential for diagnosis (e). In this example the tumor was tested for BRAF because histology represented PXA that frequently harbor BRAF V600E mutation. For cases that are not resolvable by histology (eg, histological features compatible with more than one tumor type) and targeted molecular testing (eg, testing result not clear or testing not established) DNA methylation profiling and consecutive copy number analysis may aid for the classification (f).

and surgery may help to control. The impact of surgery on the various rare CNS tumors is summarized in [Table 4](#).

Surgical Management of Newly Diagnosed Intracranial Tumors

Surgery is considered the first and crucial step of the standard treatment of most rare CNS tumors. The majority of observational studies demonstrated an association between a higher extent of resection and prolonged tumor control and survival.^{57–60} Gross-total resection is achievable in many cases, although risks of postoperative deficits linked to a critical location may be an issue,^{43,61} particularly in central neurocytoma,⁶² dysplastic gangliocytoma of the cerebellum,^{63,64} and DIA/DIG.⁶⁵ Gross total resection for well-circumscribed CNS WHO grade 1 tumors can produce long-term tumor control and even cure. Due to the indolent nature of these entities, long-term control can also be observed in cases with subtotal resection or even when a CSF spread is present. For instance in central neurocytoma, gross total resection has been reported to be associated with better tumor control, but not necessarily improved long-term survival

as compared to subtotal resection.⁵⁸ For tumors CNS WHO grade 2 or higher, there may also be a benefit of gross total resection, associated or not with adjuvant radiotherapy.⁶¹

Surgical Management of Tumor-Associated Epileptic Seizures

A favorable seizure outcome was obtained in more than 80% of the cases, allowing for antiepileptic drug therapy withdrawal in more than 25% of adults and children operated on for refractory epilepsy.^{8,66–68} In patients in whom a discordance between electroclinical data and imaging findings is observed following a comprehensive neurological and epileptological presurgical evaluation, invasive electrophysiological investigations, such as stereotactic electroencephalography, can be useful to tailor the resection.⁶⁸ A comprehensive systematic review focused on ganglioglioma and DNT reported significantly higher rates of seizure-freedom in patients with less than 1-year duration of epilepsy, and in patients with gross-total resection over subtotal lesionectomy.⁶⁶ Seizure outcomes did not differ between adults and children, temporal versus extra-temporal location,

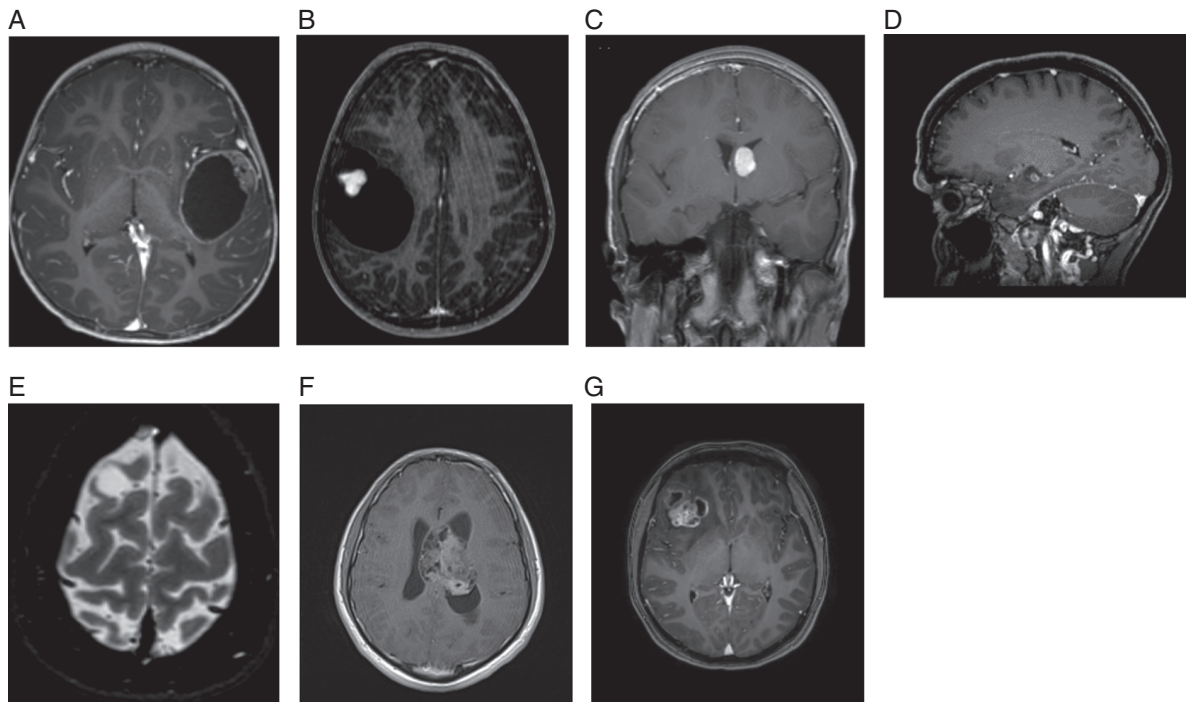

Fig. 2 A. Pilocytic astrocytoma, T1 post-contrast MRI image. B. Pleomorphic xanthoastrocytoma, T1 post-contrast MRI image. C. Subependymal giant cell astrocytoma, T1 post-contrast MRI image. D. Ganglioglioma, T1 post-contrast MRI image. E. DNT, T2-weighted MRI image. F. Central neurocytoma, T1 post-contrast MRI image. G. Extraventricular neurocytoma, T1 post-contrast MRI image.

medically controlled versus refractory seizures, or with the intraoperative use of electrocorticography.⁶⁶ Extended resection of temporal lobe tumors, with the hippocampectomy and/or corticectomy, may confer additional benefits.^{66,68}

Laser interstitial thermal therapy may have a role in small deep-seated tumors as suggested by the experience in lesional (eg, hypothalamic hamartoma and cavernoma) and non-lesional epilepsy.^{69,70}

Overall, at present there are no long-term data to guide surgical decisions in circumscribed astrocytic gliomas, glioneuronal or neuronal tumors.

Surgical Management of Hydrocephalus

In most patients, tumor-related hydrocephalus can be relieved by tumor resection without the need to address the hydrocephalus more specifically. In case of persistent hydrocephalus despite tumor resection, or in case of unresectable tumor causing hydrocephalus, shunting with or without the septostomy or endoscopic ventriculostomy is useful.

Surgical Management of Tumor-Related Cyst

In patients who present with a symptomatic tumor-related cyst or with a progressive cyst on imaging

follow-up and without growth of the other components of the tumor, the cyst can be surgically treated. If one defers the option of simultaneous tumor resection and cyst removal, the cyst can be treated by stereotactic or open surgical puncture, by fenestration of the cyst for communication with cerebral ventricles or subarachnoid spaces, or by a catheter placement either to a reservoir or a shunt from the cyst to the abdomen (ie, a cystoperitoneal shunt).

Surgical Management of Recurrent Tumors

In case of local recurrence or progression, re-resection is to be considered in selected patients to achieve both tumor and symptom control (eg, hydrocephalus or refractory seizures). The impact on survival is not clear from existing literature due to small retrospective studies with strong selection biases and significant heterogeneity.

Radiotherapy

The majority of evidence on the role of radiotherapy derives from retrospective studies and small case series. A summary of current indications of radiotherapy in the various rare CNS tumor types is summarized in [Table 4](#).

Table 4 Impact of surgery and indications for radiotherapy.

Tumor type	Impact of gross total resection	Consequences of residual tumor	Indications for radiotherapy
PA	Potential cure Hydrocephalus release Survival benefit over subtotal resection	Local tumor progression Hydrocephalus Hemorrhage (rare)	Inoperable or recurrent or aggressive tumors
HGAP	unclear due to rarity	Local tumor progression	Completely and incompletely resected tumors
PXA (grade 2)	Potential cure Seizure control	Local tumor progression Uncontrolled seizures + AEDs increase Malignant transformation	Recurrent tumors
PXA (grade 3)	Prolonging of survival Reduction of seizure burden	Local tumor progression Uncontrolled seizures + AEDs increase CSF spread	Completely and incompletely resected tumors
SEGA	Seizure control Potential cure Hydrocephalus release	Uncontrolled seizures + AEDs increase	Not indicated
Chordoid glioma	unclear due to rarity	Local tumor progression	Unknown (recurrent tumors?)
Astroblastoma <i>MN1</i> -altered	long-term survival	Local tumor progression	Inoperable or recurrent tumors
Ganglioglioma	Potential cure Seizure control	Local tumor progression Uncontrolled seizures + AEDs increase Malignant transformation (5%)	Incompletely resected tumors or aggressive tumors
Gangliocytoma	Potential cure Seizure control	Uncontrolled seizures + AEDs	Inoperable or recurrent tumors
DIG/ DIA	Long-term tumor control	Local tumor progression	Aggressive tumors
DNT	Seizure control Potential cure	Uncontrolled seizures + AEDs increase	Aggressive or recurrent tumors
DGONC	Potential Cure	Unknown	Unknown
PGNT	Longer PFS and OS	Local tumor progression	Unknown
RGNT	Time to recurrence Similar between gross Total and subtotal Resection	Local tumor progression CSF spread (rare)	Unknown
Myxoid glioneuronal tumor	Potential cure	Local tumor progression CSF spread (rare)	Commonly not indicated
DLGNT	Resection not feasible	Diffuse tumor progression	Unknown
MVNT	Potential cure Seizure control	Long stability overtime	Not indicated
Dysplastic cerebellar gangliocytoma	Potential cure	Local tumor progression	Recurrent tumors
Central Neurocytoma	Long-term tumor control Hydrocephalus release No survival benefit over subtotal resection + radiotherapy	Local tumor progression	Incompletely resected or atypical lesions
Extraventricular neurocytomas	survival benefit over subtotal resection seizure control	Local tumor progression	Incompletely resected or atypical lesions
Cerebellar liponeurocytoma	Long-term survival	Local tumor progression (also late)	Incompletely resected tumors

CNS WHO Grade 1 Tumors

There are no randomized controlled trials published and evidence on the efficacy of radiotherapy is largely based

on retrospective series.

Radiotherapy has been rarely employed in patients with WHO grade 1 tumor, either circumscribed astrocytic gliomas or glioneuronal and neuronal tumors. In a series of

348 children, diagnosed with low-grade ganglioglioma and gangliocytoma from 2004 to 2010 using the SEER dataset, Dudley et al 2015⁷¹ reported a 5-year survival of >95% for the whole population older than 1 year of age, excluding cases not located in the brainstem. Overall survival was similar between patients treated with surgery and those receiving surgery followed by adjuvant radiotherapy; however, only 11 patients received adjuvant radiotherapy. In another review reporting on 402 patients, including 342 with grade 1 gangliogliomas treated with different modalities between 1978 and 2007,⁷² 10-year local control rates were 89% after gross total resection, 90% after gross total resection plus radiotherapy, 52% after subtotal resection and 65% after subtotal resection plus radiotherapy, and 10-year overall survivals were 95%, 95%, 62%, and 74%, respectively. Subgroup analysis of patients with grade 1 ganglioglioma revealed that subtotal resection plus radiotherapy was significantly better than subtotal resection alone for local control but not for overall survival. In contrast, radiotherapy after gross-total resection did improve neither local control nor overall survival. Similar results have been shown in other studies.^{57,73}

Likewise, there are limited data also for other grade 1 tumor, including PA, PGNT, RGNT, and dysplastic gangliocytoma of the cerebellum. Data from a meta-analysis showed that less than 15% of 71 PGNT and less than 5% of 85 RGNT were treated with postoperative radiotherapy, mainly after partial resection or biopsy or in case of CSF spread.^{43,74–76}

CNS WHO Grade 2 Tumors

A review of published studies on central neurocytoma concluded that adjuvant radiotherapy after gross total resection failed to improve overall survival (OS) and progression-free survival (PFS).⁷⁷ Adjuvant radiotherapy, using doses of 54–59 Gy given in 30 fractions, after subtotal resection significantly improved PFS and OS as compared with subtotal resection alone. Higher radiation doses in the range of 55–60 Gy may result in better 5-year PFS. The value of adjuvant radiotherapy in incompletely resected tumors has been suggested in a recent review.⁷⁸

The efficacy and safety of stereotactic radiosurgery on central neurocytoma have been reported in several retrospective series with a 5- and 10-year local control in 93%–100% and 87% of patients, respectively, with up to 7% of adverse events.^{79–82}

In a systematic review on 73 patients with liponeurocytoma, treated between 1978 and 2018, a positive impact of postoperative radiotherapy on local control was seen in both patients with complete or incomplete tumor resection.⁸³ Tumor recurrence was seen in 0% and 26% of patients receiving gross-total resection with versus without adjuvant radiotherapy, respectively, and 16.7% and 77.8% of those undergoing incomplete resection with versus without adjuvant radiotherapy, respectively. Conversely, a recent retrospective study on 7 patients with the addition of a pooled analysis of individual patient data did not find any benefit in terms of PFS for the addition of postoperative radiotherapy following gross total resection.⁸⁴

Among circumscribed astrocytic gliomas, including PXA and chordoid glioma, radiotherapy is usually reserved for growing tumors that have failed prior surgery.

CNS WHO Grade 3 Tumors

The 2021 WHO classification has abolished anaplastic ganglioglioma as a recognized entity. However, there are a number of retrospective studies on the treatment of anaplastic gangliogliomas diagnosed according to the 2016 WHO Classification. These data could be considered when managing patients with gangliogliomas displaying aggressive clinical behavior, although molecular profiling is strongly recommended in such scenarios which may lead to tumor reclassification.

A subgroup analysis on 60 patients with grade 3 tumors among a series of 402 patients with ganglioglioma, treated between 1978 and 2007, suggested that subtotal resection plus adjuvant radiotherapy was significantly superior to subtotal resection alone for local control but not for overall survival.⁷² Moreover, gross total resection plus radiotherapy resulted in similar local control and survival compared with gross total resection alone. In a series of 58 patients based on the SEER registry, including both adult and pediatric cases, Selvanathan et al 2011⁸⁵ reported a 5-year overall survival of 63% without a significant difference between 21 patients receiving adjuvant radiotherapy and 37 who did not. In another multicentric retrospective study of 43 adult patients with anaplastic gangliogliomas, Terrier et al 2017⁸⁶ reported a 5-year overall survival of 24.9%. Radiotherapy (60 Gy given in 30 daily fractions of 2 Gy), alone or in combination with chemotherapy, had no impact on overall survival; however, a subgroup analysis revealed a trend toward a longer PFS in patients who underwent gross total resection plus adjuvant radiotherapy.

Among circumscribed astrocytic gliomas, adjuvant radiotherapy should be considered for PXA⁸⁷ and HGAP,⁵⁶ even if the available information is limited. In some cases of DLGNT with aggressive behavior craniospinal irradiation could be used, especially when failing chemotherapy.⁸⁸

Medical Treatments in Adults

While surgery and radiotherapy remain the mainstay of treatment, circumstances may arise where chemotherapy is left as the last option. Most commonly, this relates to tumors that have failed prior to surgery and radiation. Most patients receive chemotherapies that have demonstrated some level of efficacy in diffuse gliomas or other primary CNS tumors, extrapolating these regimens to rarer entities and the presumed CNS penetration of drugs. Rarely have trials been conducted in these uncommon tumors, and most of the literature comes from case reports or case series in which typically tumors are described in aggregate, including more often PA, PXA, ganglioglioma, and central neurocytoma.

The most common drug that has been employed in adult patients is temozolomide, given the drug's benefit in diffuse gliomas as well as its good CNS penetration,

and also other chemotherapy agents, such as carboplatin, etoposide, cyclophosphamide.^{89,90}

Bevacizumab, a monoclonal antibody targeting the VEGF-A ligand, may be utilized in the setting of salvage therapy for the control of edema and symptomatic benefit. The use of bevacizumab for the treatment of rare brain tumors is mostly based on case reports and anecdotal experience. The drug could be useful in NF1-associated optic pathways gliomas⁹¹ and PA.⁹² Still is unclear the risk of a rebound of tumor growth upon interruption of bevacizumab in responding patients.

The most innovative therapies for the treatment of rare brain tumors have arisen in the era of next-generation sequencing of tumors and genotype-specific targeted therapies. Somatic alterations in the *BRAF* gene (*BRAF* V600E mutation and *BRAF* fusions) have been repeatedly observed in PXA, PA, and ganglioglioma. In addition to multiple case reports of various agents, a large cohort of patients studied prospectively included gliomas in a large international trial of vemurafenib for *BRAF*-mutant solid tumors.⁹³ This prospective trial included 7 patients with PXA and 3 patients with ganglioglioma. Amongst the 7 patients with PXA, the best radiographic response included 1 complete response, 2 partial responses, 3 stable diseases, and 1 progressive disease. One patient with a ganglioglioma had a partial response as well. These results have been confirmed in a retrospective study on 28 patients with similar histologies: partial and complete responses accounted for 39% with a median PFS of 18 months.⁹⁴

The combination of *BRAF* inhibitor dabrafenib with the MEK inhibitor trametinib to delay the appearance of a treatment resistance has been investigated in the basket trial ROAR, which included lower and higher-grade gliomas.⁹⁵ In the high-grade glioma cohort (including PXA and 1 anaplastic ganglioglioma), the objective response rate was 33%, while in the low-grade gliomas cohort (including 4 gangliogliomas and 2 PXA) objective response rate was 69%. These data, deriving from an interim analysis of the trial, are promising, also in terms of duration of response and survival.

Additional sequencing efforts have also identified the occurrence of mutations in the neurotrophic tyrosine receptor kinase (NTRK) genes *NTRK1*, *NTRK2*, and *NTRK3* in a small subset of these tumors⁹⁶ these mutations are well characterized oncogenic drivers with a class of drugs available for effective targeting. Recently a dramatic response of a STRN- NTRK fused malignant glioneuronal tumor to larotrectinib has been reported.⁹⁷ Targeting FGFR fusions in IDH wild-type lower-grade astrocytic tumors is a novel avenue of research.⁹⁸

chemotherapy are increasingly used to avoid or delay radiotherapy. Various protocols of chemotherapy are currently employed, including the combination of carboplatin and vincristine, vinblastine, and the thioguanine/procarbazine/CCNU/vincristine (TPCV) regimen as the most common options.^{99,100} In most reports on chemotherapy, the majority of children have PAs, whose most common location is the diencephalic/chiasmatic/hypothalamic region, with the brainstem as the second most common site. These treatments are usually administered over a period of 12–18 months. Response to these regimens is difficult to compare across studies due to differences in the evaluation criteria. However, more consistent are the long-term results with 5-year PFS rates in the range of 35%–45% in the non-NF1 population, while PFS in NF1 patients is consistently higher in most studies, at 60%–70%.^{101,102} Consequently, a majority of LGG patients require several lines of therapy to achieve disease control. Most studies have shown that younger children, children with disseminated tumors, and children with the diencephalic syndrome at diagnosis tend to have a higher rate of progression.^{101,103,104}

Over the last 10 years, several groups have contributed to a better characterization of the molecular landscape of pediatric LGG and have reported a number of additional alterations involving a large majority the RAS/MAPK pathway.^{19,31,105–107} In addition to the KIAA1549:*BRAF* fusion and germline NF1 mutations, pediatric LGG can exhibit *BRAF*V600E mutations, *FGFR1/2* alterations (duplications, fusion, or mutations), mutations in *MAP2K1*, *PDGFRA*, as well as fusions involving *NTRK*, *ROS1*, or *ALK*. As the large majority harbor alterations of the MAPK pathways, pediatric LGG have been considered as a canonical single pathway disease. The recent study of 1000 pediatric LGG identified driver mutations in 84% of the specimens of which only 4.6% contained alterations in genes with seemingly no direct impact on the RAS/MAPK pathway.³¹

Thus the introduction of targeted treatments in the management of paediatric LGG has been a major paradigm shift.⁹⁹ MEK inhibitors and *BRAF* inhibitors have been successfully used in pediatric LGG patients. A phase II trial of the MEK inhibitor selumetinib has shown high response rates in patients with recurrent NF1-related LGG and patients with recurrent LGG harboring the KIAA1549:*BRAF* fusion or *BRAF* V600E mutation.¹⁰⁸ A phase I/II trial of the *BRAF* inhibitor dabrafenib, that enrolled 32 patients with recurrent, refractory, or progressive disease after ≥1 standard therapy, demonstrated meaningful activity with a 1-year PFS of 85%.¹⁰⁹ Several trials are ongoing or in development, using a similar design and comparing standard chemotherapy with targeted agents. The Children's Oncology Group is comparing vincristine and carboplatin to selumetinib in newly diagnosed or previously untreated NF1-associated LGG (<https://clinicaltrials.gov/ct2/show/NCT03871257>) or in previously-untreated LGG not associated with *BRAF* V600E mutations or NF1 (<https://clinicaltrials.gov/ct2/show/NCT04166409>). LOGGIC is a phase III trial randomizing standard of care chemotherapy (vincristine and carboplatin combination or weekly vinblastine) against targeted therapy in pediatric patients with treatment-naïve pLGG requiring non-surgical management.

Medical Treatments in Children

The management of pediatric LGG that cannot be completely resected has evolved considerably over the recent decades.⁹⁹ While radiotherapy was historically the usual treatment modality for these lesions, increasing awareness of the long-term consequences of radiation has contributed to a progressive deferral or abandonment of radiotherapy, particularly in the younger population. Observation and

Table 5 General treatment recommendations

	Class of evidence	Level of recommendations
Resection is recommended to obtain a histological and molecular diagnosis and should be a gross total resection whenever feasible. When the morbidity can be significant, detailed informed preoperative counseling by a surgeon experienced in performing such surgery is important.	II	B
Early postoperative MRI should be performed to evaluate the extent of resection.	n.a.	Good practice point
Early operative intervention and gross-total resection are critically important factors in achieving seizure-freedom and should be proposed in patients presenting with seizures.	II	B
In children with a developing brain, the indication for an early operative intervention may be even stronger to achieve seizure control and freedom of medications.	IV	Good practice point
Use of intraoperative adjuncts in eloquent locations is highly advisable to improve benefit-to-risk ratio.	IV	Good practice point
The frequency of surveillance imaging with MRI should be based on the extent of resection (GTR versus non-GTR) and tumor grade/aggressiveness, and the duration be up to 5 years.	IV	Good practice point
Repeated surgery in patients with local tumor progression or recurrence should be considered	IV	Good practice point
Radiotherapy may have a role for inoperable tumors or following incomplete resection to improve local control depending on tumor grade, size, and location.	III	C
No adjuvant radiotherapy is recommended in grade 1 tumors following subtotal or gross total resection.	III	C
RT typically 50–54 Gy in 28–30 fractions, should be considered for grade 1 unresectable or large residual/progressive tumors.	IV	C
Stereotactic radiosurgery, given at doses of 12–25 Gy in 1–5 fractions, may represent an option for small size recurrent tumors.	IV	C
Adjuvant radiotherapy in grade 2 tumors should not be recommended after gross total resection	IV	C
The use of adjuvant radiotherapy in patients with incompletely resected aggressive gangliogliomas to improve local tumor control should be considered	IV	C
In patients with recurrent tumors who are no longer eligible for local treatments, chemotherapy might be warranted, particularly in patients with a good performance status.	IV	C
Consider targeted therapy with BRAF and/or MEK inhibitors in PAs, PXA, and gangliogliomas when BRAF altered.	III	C
Consider targeted therapy with the mTOR inhibitor everolimus in SEGAs with pharmacoresistant seizures.	II	B
For patients with substantial edema or mass effect resulting in neurologic dysfunction, bevacizumab may be a reasonable treatment.	IV	C
Sequencing to identify molecular targets is advocated for diagnostic clarification and to direct potential targeted therapy for incompletely resected or recurrent tumors.	IV	C

Based on mTOR pathway hyperactivation, mTOR inhibitors have been investigated in SEGAs. Thus far, everolimus has shown a favorable pharmacokinetic characteristics and activity on both tumor growth and seizures in clinical trials^{110,111} thus it has been approved by FDA and EMA for SEGAs needing treatment outside of surgery. Following full-dose treatment, a reduced dosage of everolimus for maintenance seems a rational therapeutic option to minimize adverse events while maintaining tumor stability.¹¹² mTOR inhibitors appear to be safe in young children aged less than three years.⁵⁴

Despite the encouraging results so far, a number of important aspects remain to be further studied in the context of future clinical trials, including the question of the optimal duration of targeted treatment, the introduction of drug holidays as well as the challenge of rapid rebound of tumor growth shortly upon cessation of treatment in a fraction of patients, especially in the context of patients with BRAFV600E mutations.

Whether there is a role for targeted therapies for pediatric LGG harboring less frequent mutations is still not known, and the design of clinical trials for these rare entities is challenging.

General treatment recommendations are reported in Table 5.

Conclusions and Open Issues

Surgical resection still remains the most important therapeutic option for the majority of circumscribed astrocytic gliomas, glioneuronal, and neuronal tumors, while radiation therapy is commonly reserved for aggressive or recurrent tumors. New basket and umbrella trials, including both adults and children, are being designed to investigate the impact of new targeted agents.

The increasing integration of morphological with molecular data and definition of biologically “clean” entities with the different outcomes will progressively lead to tailored treatments based on molecular pathogenesis. New trial designs, including among others basket trials, are now needed when druggable pathways are identified across different and rare tumor types.

Funding

No Fundings have been received for drawing this guideline

Conflict of interest statement

RR has received honoraria for lectures or advisory boards from Bayer, Novocure, UCB. DC reports grants from Novocure, has received honoraria for lectures from the World Federation of Neuro-Oncology Societies (WFNOS), receives royalties for IDH1 R132H -specific antibody from DIANOVA GmbH, receives royalties for BRAF V600E mutation-specific antibody from Roche

Diagnostics and holds a patent for a DNA-methylation based method for classifying tumor species. ADW Nothing to declare. JP has received honoraria for lectures or advisory boards from Kyowa Kirin Pharma, Medac, Novocure, and UCB. GM Nothing to declare. TJK Nothing to declare. EB has received Grants (to the Institution) from Roche and BMS for clinical trials and honoraria for the Advisory board from Novartis. GT has served on advisory boards of AbbVie, Bayer, and Boehringer Ingelheim, received consulting fees from AbbVie and Bayer; received speaker fees from Medac and Novocure; received travel grants from Novocure, Medac; received research grants from Roche Diagnostics and Medac. EA has received honoraria for lectures or advisory boards from UCB and Novartis. ASJ Nothing to declare. SMP reports grants from the ITCC-P4 IMI-2 project funded by the EU as well as 10 EFPIA companies (www.itccp4.eu) outside the submitted work; in addition, S.M. Pfister has a patent for EP 16710700 A 20160311 (methylation-based tumor classification) issued. DS has served on advisory boards or data safety monitoring committees for Orbus, Denovo, AstraZeneca, and GlaxoSmithKline. ABL in the last 3-years outside the submitted work, reports personal fees and non-financial support from Bioclinica as an expert blinded independent reviewer of clinical and imaging data for a BMS-sponsored trial, personal fees and non-financial support from Forma, personal fees and non-financial support from Bayer, grants, personal fees and non-financial support from Orbus, grants and non-financial support from Agios/Servier, grants and non-financial support from Kadmon, grants and non-financial support from VBI Vaccines, grants and non-financial support from Beigene, grants and non-financial support from Oncoceutics/Chimerix, grants and non-financial support from Pfizer, grants and non-financial support from Genentech/Roche, non-financial support from Aeterna Zentaris, personal fees and non-financial support from PER/MJH Holdings, grants and non-financial support from BMS, grants and non-financial support from AbbVie, personal fees and non-financial support from Abbott Molecular, personal fees from Novocure, personal fees from Sapience, personal fees from Vivacitas, non-financial support from American Society of Clinical Oncology (ASCO), grants and non-financial support from Global Coalition for Adaptive Research (GCAR), non-financial support from Matheson Foundation, non-financial support from National Brain Tumor Society (NBTS), personal fees and non-financial support from Society for Neuro-Oncology (SNO), non-financial support from US Food & Drug Administration (FDA), grants from RTOG Foundation, non-financial support from NextSource, non-financial support from DelMar, non-financial support from Cordem, non-financial support from Kazia, personal fees from Fondazione AIRC (Italian Foundation for Cancer Research), grants, personal fees and non-financial support from Karyopharm, grants and non-financial support from Semus, personal fees from Elsevier, non-financial support from OligoNation, grants and non-financial support from Novartis, grants, personal fees and non-financial support from QED, grants and personal fees from NIH/NCI. DAS nothing to declare. RS has received honoraria for lectures or advisory boards from Astra Zeneca, Theramex, Puma Technology, Mundipharma. MW has received research grants from Apogenix, Merck, Sharp & Dohme, Merck (EMD), Philogen and Quercis, and honoraria for lectures or advisory board participation or consulting from Adastr, Bayer, Bristol Meyer Squibb, Medac, Merck, Sharp & Dohme, Merck (EMD), Nerviano Medical Sciences, Novartis, Orbus, Philogen and y-Mabs. MP has received honoraria for lectures,

consultation, or advisory board participation from the following for-profit companies: Bayer, Bristol-Myers Squibb, Novartis, Gerson Lehrman Group (GLG), CMC Contrast, GlaxoSmithKline, Mundipharma, Roche, BMJ Journals, MedMedia, Astra Zeneca, AbbVie, Lilly, Medahead, Daiichi Sankyo, Sanofi, Merck Sharp & Dome, Tocagen, Adastra, Gan & Lee Pharmaceuticals. AI has received, outside the submitted work, research grants from Carthera, Transgene, Sanofi, Air Liquide, Servier, Nutritheragene; honoraria for the advisory board from Leo Pharma, Novocure, and Boehringer Ingelheim Oncology; travel funding from Novocure, Carthera, and Leo Pharma. PYW has received honoraria for lectures, consultation, or advisory board participation from the following for-profit companies: Agios, Astra Zeneca, Bayer, Black Diamond, Boehringer Ingelheim, Boston Pharmaceuticals, Celularity, Chimerix, Day One Bio, Genenta, Glaxo Smith Kline, Karyopharm, Merck, Mundipharma, Novartis, Novocure, Nuvation Bio, Prelude Therapeutics, Sagimet, Sapience, Servier, Vascular Biogenics, VBI Vaccines and research support from Astra Zeneca/Medimmune, Celgene, Chimerix, Eli Lilly, Genentech/Roche, Kazia, MediciNova, Merck, Novartis, Nuvation Bio, Servier, Vascular Biogenics, VBI Vaccines. MvdB has received honoraria from AGIOS, Carthera, Genenta, Nerviano, Chimerix, Astra Zeneca, Boehringer Ingelheim.

Authorship statement

RR has coordinated the initiative by assigning the different tasks and pulling together the different sections. RR, DC, ADW, JP, GM, TJK, EB, GT, RS have drawn the first draft of the manuscript as writing group. EA, ASJ, SMP, DS, ABL, DAS, MW, MP, AI, PYW, MJvdB reviewed the first and second drafts. All Authors reviewed and approved the final version of the manuscript

References

- Louis DN, Perry A, Wesseling P, et al. The 2021 WHO classification of tumors of the central nervous system: a summary. *Neuro Oncol*. 2021;23(8):1231–1251.
- Ostrom QT, Gittleman H, Truitt G, et al. CBTRUS Statistical Report: primary brain and other central nervous system tumors diagnosed in the United States in 2011–2015. *Neuro Oncol*. 2018;20(suppl_4):1–86.
- Khatua S, Gutmann DH, Packer RJ. Neurofibromatosis type 1 and optic pathway glioma: molecular interplay and therapeutic insights. *Pediatr Blood Cancer*. 2018;65(3):1–7.
- Cotter JA. An update on the central nervous system manifestations of tuberous sclerosis complex. *Acta Neuropathol*. 2020;139(4):613–624.
- Packer RJ, Iavarone A, Jones DTW, et al. Implications of new understandings of gliomas in children and adults with NF1: report of a consensus conference. *Neuro Oncol*. 2020;22(6):773–784.
- Fisher MJ, Jones DTW, Li Y, et al. Integrated molecular and clinical analysis of low-grade gliomas in children with neurofibromatosis type 1 (NF1). *Acta Neuropathol*. 2021;141(4):605–617.
- Brainin M, Barnes M, Baron JC, et al. Guidance for the preparation of neurological management guidelines by EFNS scientific task forces—revised recommendations 2004. *Eur J Neurol*. 2004;11(9):577–581.
- van Breemen MS, Wilms EB, Vecht CJ. Epilepsy in patients with brain tumors: epidemiology, mechanisms, and management. *Lancet Neurol*. 2007;6(5):421–430.
- Thom M, Toma A, An S, et al. One hundred and one dysembryoplastic neuroepithelial tumors: an adult epilepsy series with immunohistochemical, molecular genetic, and clinical correlations and a review of the literature. *J Neuropathol Exp Neurol*. 2011;70(10):859–878.
- Rudà R, Bello L, Duffau H, Soffietti R. Seizures in low-grade gliomas: natural history, pathogenesis, and outcome after treatments. *Neuro Oncol*. 2012;14 Suppl 4(Suppl 4):iv55–64.
- Zanella M, Pagès M, Roux A, et al. Epileptic seizures in anaplastic gangliogliomas. *Br J Neurosurg*. 2017;31(2):227–233.
- Luyken C, Blumcke I, Fimmers R, et al. The spectrum of long-term epilepsy-associated tumors: long-term seizure and tumor outcome and neurological aspects. *Epilepsia*. 2003;44(6):822–830.
- Louis DN, Perry A, Reifenberger G, et al. The 2016 World Health Organization Classification of Tumors of the Central Nervous System: a summary. *Acta Neuropathol*. 2016;131(6):803–820.
- Huse JT, Edgar M, Halliday J, et al. Multinodular and vacuolating neuronal tumors of the cerebrum: 10 cases of a distinctive seizure-associated lesion. *Brain Pathol*. 2013;23(5):515–524.
- Reinhardt A, Stichel D, Schrimpf D, et al. Anaplastic astrocytoma with piloid features, a novel molecular class of IDH wildtype glioma with recurrent MAPK pathway, CDKN2A/B and ATRX alterations. *Acta Neuropathol*. 2018;136(2):273–291.
- Solomon DA, Korshunov A, Sill M, et al. Myxoid glioneuronal tumor of the septum pellucidum and lateral ventricle is defined by a recurrent PDGFRA p.K385 mutation and DNT-like methylation profile. *Acta Neuropathol*. 2018;136(2):339–343.
- Deng MY, Sill M, Sturm D, et al. Diffuse glioneuronal tumor with oligodendroglioma-like features and nuclear clusters (DGONC)—a molecularly defined glioneuronal CNS tumor class displaying recurrent monosomy 14. *Neuropathol Appl Neurobiol*. 2020;46(5):422–430.
- Pickles JC, Mankad K, Aizpurua M, et al. A case series of diffuse glioneuronal tumors with oligodendroglioma-like features and nuclear clusters (DGONC). *Neuropathol Appl Neurobiol*. 2021;47(3):464–467.
- Jones DT, Hutter B, Jager N, et al. Recurrent somatic alterations of FGFR1 and NTRK2 in pilocytic astrocytoma. *Nature Genet*. 2013;45(8):927–932.
- Phillips JJ, Gong H, Chen K, et al. The genetic landscape of anaplastic pleomorphic xanthoastrocytoma. *Brain Pathol*. 2019;29(1):85–96.
- Sharma M, Ralte A, Arora R, et al. Subependymal giant cell astrocytoma: a clinicopathological study of 23 cases with special emphasis on proliferative markers and expression of p53 and retinoblastoma gene proteins. *Pathology*. 2004;36(2):139–144.
- Bongaarts A, Giannikou K, Reinten RJ, et al. Subependymal giant cell astrocytomas in tuberous sclerosis complex have consistent TSC1/TSC2 biallelic inactivation, and no BRAF mutations. *Oncotarget*. 2017;8(56):95516–95529.
- Bongaarts A, van Scheppingen J, Korotkov A, et al. The coding and non-coding transcriptional landscape of subependymal giant cell astrocytomas. *Brain*. 2020;143(1):131–149.
- Jansen AC, Belousova E, Benedik MP, et al. Clinical characteristics of subependymal giant cell astrocytoma in tuberous sclerosis complex. *Front Neurol*. 2019;10:705.
- Goode B, Mondal G, Hyun M, et al. A recurrent kinase domain mutation in PRKCA defines chordoid glioma of the third ventricle. *Nat Commun*. 2018;9(1):810.
- Alhalabi KT, Stichel D, Sievers P, et al. PATZ1 fusions define a novel molecularly distinct neuroepithelial tumor entity with a broad histological spectrum. *Acta Neuropathol*. 2021;142(5):841–857.

27. Blümcke I, Coras R, Wefers AK, et al. Review: challenges in the histopathological classification of ganglioglioma and DNT: microscopic agreement studies and a preliminary genotype-phenotype analysis. *Neuropathol Appl Neurobiol.* 2019;45(2):95–107.
28. Blümcke I, Giencke K, Wardelmann E, et al. The CD34 epitope is expressed in neoplastic and malformative lesions associated with chronic, focal epilepsies. *Acta Neuropathol.* 1999;97(5):481–490.
29. Schindler G, Capper D, Meyer J, et al. Analysis of BRAF V600E mutation in 1,320 nervous system tumors reveals high mutation frequencies in pleomorphic xanthoastrocytoma, ganglioglioma and extra-cerebellar pilocytic astrocytoma. *Acta Neuropathol.* 2011;121(3):397–405.
30. Pekmezci M, Villanueva-Meyer JE, Goode B, et al. The genetic landscape of ganglioglioma. *Acta Neuropathol Commun.* 2018;6(1):47.
31. Ryall S, Zapotocky M, Fukuoka K, et al. Integrated molecular and clinical analysis of 1,000 pediatric low-grade gliomas. *Cancer Cell.* 2020;37(4):569–583.e5.
32. Wang AC, Jones DTW, Abecassis IJ, et al. Desmoplastic infantile ganglioglioma/astrocytoma (DIG/DIA) are distinct entities with frequent BRAFV600 mutations. *Mol Cancer Res.* 2018;16(10):1491–1498.
33. Rivera B, Gayden T, Carrot-Zhang J, et al. Germline and somatic FGFR1 abnormalities in dysembryoplastic neuroepithelial tumors. *Acta Neuropathol.* 2016;131(6):847–863.
34. Hou Y, Pinheiro J, Sahm F, et al. Papillary glioneuronal tumor (PGNT) exhibits a characteristic methylation profile and fusions involving PRKCA. *Acta Neuropathol.* 2019;137(5):837–846.
35. Sievers P, Appay R, Schrimpf D, et al. Rosette-forming glioneuronal tumors share a distinct DNA methylation profile and mutations in FGFR1, with recurrent co-mutation of PIK3CA and NF1. *Acta Neuropathol.* 2019;138(3):497–504.
36. Lucas CG, Gupta R, Doo P, et al. Comprehensive analysis of diverse low-grade neuroepithelial tumors with FGFR1 alterations reveals a distinct molecular signature of rosette-forming glioneuronal tumor. *Acta Neuropathol Commun.* 2020;8(1):151.
37. Pekmezci M, Stevers M, Phillips JJ, et al. Multinodular and vacuolating neuronal tumor of the cerebrum is a clonal neoplasm defined by genetic alterations that activate the MAP kinase signaling pathway. *Acta Neuropathol.* 2018;135(3):485–488.
38. Dragoo DD, Taher A, Wong VK, et al. PTEN hamartoma tumor syndrome/Cowden syndrome: genomics, oncogenesis, and imaging review for associated lesions and malignancy. *Cancers (Basel).* 2021;13(13):3120.
39. Sievers P, Stichel D, Schrimpf D, et al. FGFR1:TACC1 fusion is a frequent event in molecularly defined extraventricular neurocytoma. *Acta Neuropathol.* 2018;136(2):293–302.
40. Capper D, Jones DTW, Sill M, et al. DNA methylation-based classification of central nervous system tumors. *Nature.* 2018;555(7697):469–474.
41. Capper D, Stichel D, Sahm F, et al. Practical implementation of DNA methylation and copy-number-based CNS tumor diagnostics: the Heidelberg experience. *Acta Neuropathol.* 2018;136(2):181–210.
42. Perez E, Capper D. Invited review: DNA methylation-based classification of paediatric brain tumors. *Neuropathol Appl Neurobiol.* 2020;46(1):28–47.
43. Ajithkumar T, Imbulgoda N, Rees E, et al. Uncommon low-grade brain tumors. *Neuro Oncol.* 2019;21(2):151–166.
44. Abdel Razek AAK, Elsebaie NA, Zamora C, Castillo M. Imaging of neuronal and mixed glioneuronal tumors. *J Comput Assist Tomogr.* 2020;44(3):356–369.
45. Ellingson BM, Bendszus M, Boxerman J, et al. Consensus recommendations for a standardized brain tumor imaging protocol in clinical trials. *Neuro Oncol.* 2015;17(9):1188–1198.
46. van den Bent MJ, Wefel JS, Schiff D, et al. Response assessment in neuro-oncology (a report of the RANO group): assessment of outcome in trials of diffuse low-grade gliomas. *Lancet Oncol.* 2011;12(6):583–593.
47. Erker C, Tamrazi B, Poussaint TY, et al. Response assessment in paediatric high-grade glioma: recommendations from the response assessment in pediatric neuro-oncology (RAPNO) working group. *Lancet Oncol.* 2020;21(6):e317–e329.
48. Fangusaro J, Witt O, Hernáiz Driever P, et al. Response assessment in paediatric low-grade glioma: recommendations from the Response Assessment in Pediatric Neuro-Oncology (RAPNO) working group. *Lancet Oncol.* 2020 Jun;21(6):e305–e316.
49. Calixto NC, Simão GN, Dos Santos AC, et al. Monitoring optic chiasmatic-hypothalamic glioma volumetric changes by MRI in children under clinical surveillance or chemotherapy. *Childs Nerv Syst.* 2019;35(1):63–72.
50. Ellingson BM, Kim GHJ, Brown M, et al. Volumetric measurements are preferred in the evaluation of mutant IDH inhibition in non-enhancing diffuse gliomas: evidence from a phase I trial of ivosidenib. *Neuro Oncol.* 2022;24(5):770–778.
51. Stevens SP, Main C, Bailey S, et al. The utility of routine surveillance screening with magnetic resonance imaging (MRI) to detect tumor recurrence in children with low-grade central nervous system (CNS) tumors: a systematic review. *J Neurooncol.* 2018;139(3):507–522.
52. Zaazoue MA, Manley PE, Mehdar MA, et al. Optimizing postoperative surveillance of pediatric low-grade glioma using tumor behavior patterns. *Neurosurgery.* 2020;86(2):288–297.
53. Roessler K, Hofmann A, Sommer B, et al. Resective surgery for medically refractory epilepsy using intraoperative MRI and functional neuronavigation: the Erlangen experience of 415 patients. *Neurosurg Focus.* 2016;40(3):E15.
54. Northrup H, Aronow ME, Bebin EM, et al. International tuberous sclerosis complex consensus group. Updated international tuberous sclerosis complex diagnostic criteria and surveillance and management recommendations. *Pediatr Neurol.* 2021;123:50–66.
55. Al-Hajri A, Al-Mughairi S, Somani A, et al. Pathology-MRI correlations in diffuse low-grade epilepsy associated tumors. *J Neuropathol Exp Neurol.* 2017;76(12):1023–1033.
56. Bender K, Perez E, Chirica M, et al. High-grade astrocytoma with piloid features (HGAP): the Charité experience with a new central nervous system tumor entity. *J Neurooncol.* 2021;153(1):109–120.
57. Compton JJ, Laack NN, Eckel LJ, et al. Long-term outcomes for low-grade intracranial ganglioglioma: 30-year experience from the Mayo Clinic. *J Neurosurg.* 2012;117(5):825–830.
58. Zacharoulis S, Morales La Madrid A, et al. Central versus extraventricular neurocytoma in children: a clinicopathologic comparison and review of the literature. *J Pediatr Hematol Oncol.* 2016;38(6):479–485.
59. Bond KM, Hughes JD, Porter AL, et al. Adult pilocytic astrocytoma: an institutional series and systematic literature review for extent of resection and recurrence. *World Neurosurg.* 2018;110:276–283.
60. Giordano F, Moscheo C, Lenge M, et al. Neurosurgical treatment of subependymal giant cell astrocytomas in tuberous sclerosis complex: a series of 44 surgical procedures in 31 patients. *Childs Nerv Syst.* 2020;36(5):951–960.
61. Bartek J, Jr, Dhawan S, Thurin E, et al. Short-term outcome following surgery for rare brain tumor entities in adults: a Swedish nation-wide registry-based study and comparison with SEER database. *J Neurooncol.* 2020;148(2):281–290.
62. Kim JW, Kim DG, Kim IK, et al. Central neurocytoma: long-term outcomes of multimodal treatments and management strategies based on 30 years' experience in a single institute. *Neurosurg.* 2013;72(3):407–414.
63. Wang Q, Zhang S, Cheng J, et al. Lhermitte-Duclos disease: clinical study with long-term follow-up in a single institution. *Clin Neurol Neurosurg.* 2017;162:53–58.
64. Wilson CP, Chakraborty AR, Pelargos PE, et al. Rosette-forming glioneuronal tumor: an illustrative case and a systematic review. *Neurooncol Adv.* 2020;2(1):vdaa116.

65. Bianchi F, Tamburrini G, Massimi L, Caldarelli M. Supratentorial tumors typical of the infantile age: desmoplastic infantile ganglioglioma (DIG) and astrocytoma (DIA). A review. *Childs Nerv Syst.* 2016;32(10):1833–1838.
66. Englot DJ, Berger MS, Barbaro NM, Chang EF. Factors associated with seizure freedom in the surgical resection of glioneuronal tumors. *Epilepsia.* 2012;53(1):51–57.
67. Southwell DG, Garcia PA, Berger MS, Barbaro NM, Chang EF. Long-term seizure control outcomes after resection of gangliogliomas. *Neurosurg.* 2012;70(6):1406–1413; discussion 1413–1414.
68. Devaux B, Chassoux F, Landré E, et al. Surgery for dysembryoplastic neuroepithelial tumors and gangliogliomas in eloquent areas. Functional results and seizure control. *Neurochir.* 2017;63(3):227–234.
69. Le S, Ho AL, Fisher RS, et al. Laser interstitial thermal therapy (LITT): seizure outcomes for refractory mesial temporal lobe epilepsy. *Epilepsy Behav.* 2018;89:37–41.
70. Satzer D, Tao JX, Issa NP, et al. Stereotactic laser interstitial thermal therapy for epilepsy associated with solitary and multiple cerebral cavernous malformations. *Neurosurg Focus.* 2020 Apr 1;48(4):E12.
71. Dudley RW, Torok MR, Gallegos DR, et al. Pediatric low-grade ganglioglioma: epidemiology, treatments, and outcome analysis on 348 children from the surveillance, epidemiology, and end results database. *Neurosurgery.* 2015;76(3):3139; discussion 319; quiz 319; discussion 319; quiz 319–320.
72. Rades D, Zwick L, Leppert J, et al. The role of postoperative radiotherapy for the treatment of gangliogliomas. *Cancer.* 2010;116(2):432–442.
73. Luyken C, Blümcke I, Fimmers R, et al. Supratentorial gangliogliomas: histopathologic grading and tumor recurrence in 184 patients with a median follow-up of 8 years. *Cancer.* 2004;101(1):146–155.
74. Ishkanian A, Laperriere NJ, Xu W, et al. Upfront observation versus radiation for adult pilocytic astrocytoma. *Cancer.* 2011;117(17):4070–4079.
75. Schlammann A, von Bueren AO, Hagel C, et al. An individual patient data meta-analysis on characteristics and outcome of patients with papillary glioneuronal tumor, rosette glioneuronal tumor with neuroepithelial islands and rosette forming glioneuronal tumor of the fourth ventricle. *PLoS One.* 2014;9(7):e101211.
76. Brown PD, Anderson SK, Carrero XW, et al. Adult patients with supratentorial pilocytic astrocytoma: long-term follow-up of prospective multicenter clinical trial NCCTG-867251 (Alliance). *Neurooncol Pract.* 2015;2(4):199–204.
77. Rades D, Fehlaue F. Treatment options for central neurocytoma. *Neurology.* 2002;59(8):1268–1270.
78. Mahavadi AK, Patel PM, Kuchakulla M, et al. Central neurocytoma treatment modalities: a systematic review assessing the outcomes of combined maximal safe resection and radiotherapy with gross total resection. *World Neurosurg.* 2020;137:e176–e182.
79. Garcia RM, Ivan ME, Oh T, Barani I, Parsa AT. Intraventricular neurocytomas: a systematic review of stereotactic radiosurgery and fractionated conventional radiotherapy for residual or recurrent tumors. *Clin Neurol Neurosurg.* 2014;117:55–64.
80. Bui TT, Lagman C, Chung LK, et al. Systematic analysis of clinical outcomes following stereotactic radiosurgery for central neurocytoma. *Brain Tumor Res Treat.* 2017;5(1):10–15.
81. Hung YC, Lee CC, Yang HC, et al. Stereotactic radiosurgery for central neurocytomas: an international multicenter retrospective cohort study. *J Neurosurg.* 2020;134(3):1122–1131.
82. Akyoldas G, Samanci Y, Tugcu ES, Peker S. Gamma knife radiosurgery for the treatment of central neurocytoma: a single-institution experience of 25 patients. *Neurosurg Rev.* 2021;44(6):3427–3435.
83. Gembuch O, Junker A, Mönninghoff C, et al. Liponeurocytoma: systematic review of a rare entity. *World Neurosurg.* 2018;120:214–233.
84. Zuo P, Sun T, Gu G, et al. Surgical management and clinical outcomes of cerebellar liponeurocytomas—a report of seven cases and a pooled analysis of individual patient data. *Neurosurg Rev.* 2022;45(2):1747–1757.
85. Selvanathan SK, Hammouche S, Salminen HJ, Jenkinson MD. Outcome and prognostic features in anaplastic ganglioglioma: analysis of cases from the SEER database. *J Neurooncol.* 2011;105(3):539–545.
86. Terrier LM, Bauchet L, Rigau V, et al. Natural course and prognosis of anaplastic gangliogliomas: a multicenter retrospective study of 43 cases from the French Brain Tumor Database. *Neuro Oncol.* 2017;19(5):678–688.
87. Alshantti K, Nadarajan C, Mijol MM, Mat Zin AA. Anaplastic pleomorphic xanthoastrocytoma: a rare variant of astrocytoma. *Cureus.* 2022;14(3):e23060.
88. Aguilera D, Castellino RC, Janss A, et al. Clinical responses of patients with diffuse leptomeningeal glioneuronal tumors to chemotherapy. *Childs Nerv Syst.* 2018;34(2):329–334.
89. Johnson MO, Kirkpatrick JP, Patel MP, et al. The role of chemotherapy in the treatment of central neurocytoma. *CNS Oncol.* 2019;8(3):CNS41.
90. Gregory TA, Chumbley LB, Henson JW, Theeler BJ. Adult pilocytic astrocytoma in the molecular era: a comprehensive review. *CNS Oncol.* 2021;10(1):CNS68.
91. Theeler BJ, Ellezam B, Yust-Katz S, et al. Prolonged survival in adult neurofibromatosis type I patients with recurrent high-grade gliomas treated with bevacizumab. *J Neurol.* 2014;261(8):1559–1564.
92. Wasilewski A, Mohile N. Durable response to bevacizumab in adults with recurrent pilocytic astrocytoma. *CNS Oncol.* 2018;7(3):CNS26.
93. Kaley T, Touat M, Subbiah V, et al. BRAF inhibition in BRAFV600-mutant gliomas: results from the VE-BASKET study. *J Clin Oncol.* 2018;36(35):3477–3484.
94. Berzoro G, Bellu L, Baldini C, et al. Sustained tumor control with MAPK inhibition in BRAF V600-mutant adult glial and glioneuronal tumors. *Neurology.* 2021;97(7):e673673–e673683.
95. Wen PY, Stein A, van den Bent M, et al. Dabrafenib plus trametinib in patients with BRAFV600E-mutant low-grade and high-grade glioma (ROAR): a multicentre, open-label, single-arm, phase 2, basket trial. *Lancet Oncol.* 2022;23(1):53–64.
96. Torre M, Vasudevaraja V, Serrano J, et al. Molecular and clinicopathologic features of gliomas harboring NTRK fusions. *Acta Neuropathol Commun.* 2020;8(1):107.
97. Boyer J, Birzu C, Bielle F, et al. Dramatic response of STRN-NTRK-fused malignant glioneuronal tumor to larotrectinib in adult. *Neuro Oncol.* 2021;23(7):1200–1202.
98. Kim PL. Targeting gene fusions in glioma. *Curr Opin Neurol.* 2021 Dec 1;34(6):840–847.
99. Packer RJ, Pfister S, Bouffet E, et al. Pediatric low-grade gliomas: implications of the biologic era. *Neuro Oncol.* 2017;19(6):750–761.
100. Lassaletta A, Scheinemann K, Zelcer SM, et al. Phase II weekly vinblastine for chemotherapy-naïve children with progressive low-grade glioma: a Canadian pediatric brain tumor consortium study. *J Clin Oncol.* 2016;34(29):3537–3543.
101. Ater JL, Zhou T, Holmes E, et al. Randomized study of two chemotherapy regimens for treatment of low-grade glioma in young children: a report from the Children's Oncology Group. *J Clin Oncol.* 2012;30(21):2641–2647.
102. Ater JL, Xia C, Mazewski CM, et al. Nonrandomized comparison of neurofibromatosis type 1 and non-neurofibromatosis type 1 children who received carboplatin and vincristine for progressive low-grade glioma: A report from the Children's Oncology Group. *Cancer.* 2016;122(12):1928–1936.
103. Gnekow AK, Falkenstein F, von Hornstein S, et al. Long-term follow-up of the multicenter, multidisciplinary treatment study HIT-LGG-1996 for low-grade glioma in children and adolescents of the German Speaking Society of Pediatric Oncology and Hematology. *Neuro Oncol.* 2012;14(10):1265–1284.

104. Gnekow AK, Walker DA, Kandels D, et al. A European randomised controlled trial of the addition of etoposide to standard vincristine and carboplatin induction as part of an 18-month treatment programme for childhood (≤ 16 years) low grade glioma—A final report. *Eur J Cancer*. 2017;81:206–225.
105. Zhang J, Wu G, Miller CP, et al. Whole-genome sequencing identifies genetic alterations in pediatric low-grade gliomas. *Nature Genet*. 2013;45(6):602–612.
106. Qaddoumi I, Orisme W, Wen J, et al. Genetic alterations in uncommon low-grade neuroepithelial tumors: BRAF, FGFR1, and MYB mutations occur at high frequency and align with morphology. *Acta Neuropathol*. 2016;131(6):833–845.
107. Jones DTW, Kieran MW, Bouffet E, et al. Pediatric low-grade gliomas: next biologically driven steps. *Neuro Oncol*. 2018;20(2):160–173.
108. Fangusaro J, Onar-Thomas A, Young Poussaint T, et al. Selumetinib in paediatric patients with BRAF-aberrant or neurofibromatosis type 1-associated recurrent, refractory, or progressive low-grade glioma: a multicentre, phase 2 trial. *Lancet Oncol*. 2019;20(7):1011–1022.
109. Hargrave DR, Bouffet E, Tabori U, et al. Efficacy and safety of dabrafenib in pediatric patients with BRAF V600 mutation-positive relapsed or refractory low-grade glioma: results from a phase I/IIa study. *Clin Cancer Res*. 2019;25(24):7303–7311.
110. Krueger DA, Care MM, Holland K, et al. Everolimus for subependymal giant-cell astrocytomas in tuberous sclerosis. *N Engl J Med*. 2010;363(19):1801–1811.
111. Ebrahimi-Fakhari D, Franz DN. Pharmacological treatment strategies for subependymal giant cell astrocytoma (SEGA). *Expert Opin Pharmacother*. 2020;21(11):1329–1336.
112. Bobeff K, Krajewska K, Baranska D, et al. Maintenance therapy with everolimus for subependymal giant cell astrocytoma in patients with tuberous sclerosis—final results from the EMINENTS study. *Front Neurol*. 2021;12:581102.