



OPEN ACCESS

EDITED BY

Rita Citraro,
University Magna Graecia of Catanzaro,
Italy

REVIEWED BY

Jyotirmoy Banerjee,
All India Institute of Medical Sciences,
India

*CORRESPONDENCE

Ángel Aledo-Serrano,
aaledo@neurologiaclinica.es

SPECIALTY SECTION

This article was submitted to
Neuropharmacology,
a section of the journal
Frontiers in Pharmacology

RECEIVED 11 July 2022

ACCEPTED 14 September 2022

PUBLISHED 06 October 2022

CITATION

Sánchez-Villalobos JM,
Aledo-Serrano Á, Villegas-Martínez I,
Shaikh MF and Alcaraz M (2022),
Epilepsy treatment in neuro-oncology:
A rationale for drug choice in common
clinical scenarios.
Front. Pharmacol. 13:991244.
doi: 10.3389/fphar.2022.991244

COPYRIGHT

© 2022 Sánchez-Villalobos, Aledo-Serrano, Villegas-Martínez, Shaikh and Alcaraz. This is an open-access article distributed under the terms of the [Creative Commons Attribution License \(CC BY\)](https://creativecommons.org/licenses/by/4.0/). The use, distribution or reproduction in other forums is permitted, provided the original author(s) and the copyright owner(s) are credited and that the original publication in this journal is cited, in accordance with accepted academic practice. No use, distribution or reproduction is permitted which does not comply with these terms.

Epilepsy treatment in neuro-oncology: A rationale for drug choice in common clinical scenarios

José Manuel Sánchez-Villalobos^{1,2}, Ángel Aledo-Serrano^{3*},
Irene Villegas-Martínez¹, Mohd Farooq Shaikh⁴ and
Miguel Alcaraz⁵

¹Department of Neurology, University Hospital Complex of Cartagena, Murcia, Spain, ²Department of Cell Biology and Histology, School of Medicine, Regional Campus of International Excellence, "Campus Mare Nostrum", IMIB-Arrixaca, University of Murcia, Murcia, Spain, ³Epilepsy Program, Department of Neurology, Ruber International Hospital, Madrid, Spain, ⁴Neuropharmacology Research Laboratory, Jeffrey Cheah School of Medicine and Health Sciences, Monash University Malaysia, Bandar Sunway, Selangor, Malaysia, ⁵Department of Radiology and Physical Medicine, School of Medicine, Regional Campus of International Excellence, "Campus Mare Nostrum", IMIB-Arrixaca, University of Murcia, Murcia, Spain

Epilepsy represents a challenge in the management of patients with brain tumors. Epileptic seizures are one of the most frequent comorbidities in neuro-oncology and may be the debut symptom of a brain tumor or a complication during its evolution. Epileptogenic mechanisms of brain tumors are not yet fully elucidated, although new factors related to the underlying pathophysiological process with possible treatment implications have been described. In recent years, the development of new anti-seizure medications (ASM), with better pharmacokinetic profiles and fewer side effects, has become a paradigm shift in many clinical scenarios in neuro-oncology, being able, for instance, to adapt epilepsy treatment to specific features of each patient. This is crucial in several situations, such as patients with cognitive/psychiatric comorbidity, pregnancy, or advanced age, among others. In this narrative review, we provide a rationale for decision-making in ASM choice for neuro-oncologic patients, highlighting the strengths and weaknesses of each drug. In addition, according to current literature evidence, we try to answer some of the most frequent questions that arise in daily clinical practice in patients with epilepsy related to brain tumors, such as, which patients are the best candidates for ASM and when to start it, what is the best treatment option for each patient, and what are the major pitfalls to be aware of during follow-up.

KEYWORDS

antiseizure medication, brain tumor, glial tumor, seizure, sodium channel blockers, precision medicine

Abbreviations: AMPA, alpha-amino-3-hydroxy-5-methyl-4-isoxazole propionic acid; ASM, antiseizure medication; BM, brain metastasis; BTRE, brain metastasis-related epilepsy; DNET, disemryoplastic neuroepithelial tumors; GABA, gamma-aminobutyric acid; IDH, isocitrate dehydrogenase; LEATs, low-grade epilepsy-associated tumors; NMDA, N-methyl-D-aspartate; SCBs, sodium channel blockers; SRS, stereotactic radiosurgery; SV2a, synaptic vesicle protein 2a.

1 Introduction

Epileptic seizures are one of the most frequent comorbidities in neuro-oncology and can be either the initial symptom of a brain tumor or a complication during its evolution. Epilepsy is more frequent in primary tumors than in brain metastases (Glantz et al., 2000), although the latter represent the most frequent intracranial tumor (Sánchez-Villalobos et al., 2021b). The prevalence of epilepsy also varies among primary neoplasms according to tumor type and grade, being diffuse low-grade gliomas one of the most highly epileptogenic (Glantz et al., 2000; Pallud et al., 2014).

Currently, epilepsy is a major risk factor for long-term disability in patients with brain tumor-related epilepsy (BTRE) (Maschio, 2012). This is not only due to the negative impact of seizures on quality of life (Rudà et al., 2012), but also to the morbidity associated with both somatic and neuropsychiatric side effects of antiseizure medications (ASM) (Kanner, 2016a). To date, the evidence regarding the use of ASM in BTRE patients is limited. It is overall recommended not to use those drugs with a greater enzyme-inducing effect, given the possibility of modifying the metabolism of antineoplastic drugs. The large availability of ASMs increases both the complexity of drug choice and the possibilities for tailoring treatments according to pharmacokinetics, drug-to-drug interactions, or comorbidities profile, among other factors, such as neoplasm type or genetic profile (Beltrán-Corbellini et al., 2022).

In this narrative review, we provide an overview of ASM in neuro-oncology to help with decision-making, focusing on glial tumors and highlighting the strengths and weaknesses of each ASM. In addition, according to the current evidence, this paper assesses some of the most relevant questions that arise in daily clinical practice in patients with BTRE, such as: i) which patients are the best candidates for ASM prescription; ii) when to initiate ASM; or, iii) which is the best treatment option for each patient concerning their comorbidities or clinical profiles.

2 Brief summary on molecular factors in epileptogenesis of brain tumors

Epileptogenesis of brain tumors is influenced by many factors, including tumor location, histological characteristics of the neoplasm, changes in neurotransmitter homeostasis and the peritumoral environment, changes in the integrity of the blood-brain barrier, as well as genetic factors (Ertürk Çetin et al., 2017). To date, several biological and molecular factors have been described that could be involved in the epileptogenesis of brain tumors. Some of them are listed below: with respect to glutamate, high concentrations found in the peritumoral environment would contribute to an increased risk of seizure development and recurrence

(Rosati et al., 2010; Goldstein and Feyissa, 2018; Neal et al., 2016). In gliomas, this increase in synaptic concentrations is due to changes in glial membrane transporter systems (De Groot et al., 2011). In addition, glutamergic stimulation of N-methyl-D-aspartate (NMDA) and alpha-amino-3-hydroxy-5-methyl-4-isoxazole propionic acid (AMPA) receptors can activate the intracellular signaling pathways of mammalian target of rapamycin (mTOR), AKT and mitogen-activated protein kinase (MAPK), contributing to both cell growth and epilepsy (De Groot et al., 2011; Englot et al., 2016a). GABAergic signaling is also implicated in both tumor growth and paradoxical excitatory effects mediated by alterations in neuronal and tumor cell chloride ion homeostasis related to cotransporter changes (Pallud et al., 2014). Finally, another factor studied focuses on the isocitrate dehydrogenase 1 (IDH1) enzyme. IDH catalyzes the oxidative decarboxylation of isocitrate to α -ketoglutarate, while in its mutated form, it reduces α -ketoglutarate to D-2-hydroxyglutarate (D2HG) (Turkalp et al., 2014). The D2HG product of IDH1mut can increase neuronal activity by mimicking glutamate activity at the NMDA receptor, and IDH1mut gliomas are more likely to cause seizures in patients (Chen et al., 2016). These represent only some of the molecular factors related to epileptogenesis in brain tumors, other factors such as O-6-methylguanine DNA methyltransferase (MGMT), MMP-9, BDNF, p53 and adenosine kinase (ADK) have also been proposed (Goldstein and Feyissa, 2018).

3 Treatment indication in brain tumor-related seizures: When to start and stop antiseizure medication

First, in patients with brain tumors who present with a first seizure, even in the absence of pathological findings on electroencephalogram (EEG) or a second seizure, ASM should be initiated, due to the high risk of recurrence (Chen et al., 2018). Second, there is currently sufficient evidence to discourage treatment with ASM in patients with brain tumors who did not present any seizures (Glantz et al., 2000; Englot et al., 2016a; Chen et al., 2018).

Third, regarding the perioperative use of ASM in patients with brain tumors, a recent Cochrane systematic review did not find evidence of the effectiveness of ASMs (Greenhalgh et al., 2020). Nevertheless, the addition of prophylactic ASM is perioperatively recommended in patients with brain tumors undergoing craniotomy. This treatment should be withdrawn 1 week after surgery (Kuijlen et al., 1996; Glantz et al., 2000; Iuchi et al., 2015; Englot et al., 2016a; Pourzitaki et al., 2016).

Finally, there is no current evidence-based recommendation or consensus on the duration of treatment for epilepsy-related to

TABLE 1 Main characteristics of brain tumors and their relationship with epilepsy.

Types of brain tumors	Age of Debut (years)	Approximate seizure Frequency*	Approx. seizure Freedom Frequency**	Risk Factor for seizures
Glioneural tumors ^{a, b, c}	15 (DNET), 16–19 (Ganglioglioma)	100% (DNET), 80–90% (Ganglioglioma)	70–90%	Frontotemporal, insular lobe location (Although DNET may be associated with focal cortical dysplasia, the impact of this on epileptogenicity is still unclear).
Low grade glioma ^{d, e, f}	30–45	60–75%	65–80%	Involvement of the cortex, age below 38 years old, temporal lobe location.
High grade glioma ^{d, g, h}	60 (Glioblastoma multiforme)	25–60%	40–50% (Glioblastoma multiforme)	Frontal and temporal location. Status epilepticus also more frequent in those with frontal or fronto-temporal location.
Brain Metastases ^{a, d, g, i, j}	>50	20–35%	Variable	Melanoma and lung primary tumor, hemorrhage, supratentorial location, cortical/subcortical involvement
Meningioma ^{d, k, l}	50–60	20–50%	59–70%	Peritumoral edema on neuroimaging (strongest predictor of seizures), parasagittal or convexity tumors, male sex, adults (vs. children).
Primary central nervous system lymphoma ^{a, g, m}	60–70	10–33%	Variable	Cortical involvement

*Percentage of seizure control in patients with preoperative epilepsy. ** Approx. seizure freedom frequency after optimized medical treatment. DNET: Dysembryoplastic neuroepithelial tumor. a (van Breemen et al., 2007), b (Ertürk Çetin et al., 2017), c (Bonney et al., 2016), d (Englot et al., 2016a), e (You et al., 2012), f (Lee et al., 2010), g (Goldstein and Feyissa, 2018), h (Michelucci et al., 2013), i (Singh et al., 2020), j (Wolpert et al., 2020), k (Wirsching et al., 2016), l (Englot et al., 2016b), m (Fox et al., 2019).

brain tumors (Chen et al., 2018). Among the factors to be considered in this clinical scenario, we suggest: i) optimal seizure control; ii) complete resection (or not) of the tumor; iii) EEG findings; iv) social and working particularities; v) individualized decision in agreement with patient and caregiver.

4 Antiseizure medication for brain tumor-related epilepsy

Currently, the availability of studies evaluating ASM efficacy in patients with BTRE is scarce. Nevertheless, given that epilepsy in these patients is thought to be secondary to a focal brain lesion, usually, the treatment scheme is similar to that of focal-onset epilepsies (Chen et al., 2018). Although the approach to seizures in BTRE patients is multidisciplinary and involves medical, radiotherapeutic, and surgical treatment, in his review we will focus on the use of ASMs. Similarly, although the main target of this article is the control of epilepsy in patients with glial tumors, given that many of the aspects described here are extensive to other lesions, we have considered it necessary to include a comparative table with the main clinical and epidemiological characteristics of the main intracranial lesions (Table 1). For each drug, we will describe the main aspects related to the mechanism of action, pharmacokinetics, main adverse effects, as well as the evidence on the drug in BTRE (Table 2 and Figure 1).

4.1 Synaptic vesicles protein 2A binders

4.1.1 Levetiracetam

Levetiracetam is an (S)-enantiomer of the ethyl analog of piracetam (Wright et al., 2013). Although the precise mechanism is unknown, in animal models it has been shown to bind to the synaptic vesicle protein 2a (SV2a) (Lynch et al., 2004), an integral transmembrane glycoprotein ubiquitously expressed in all synaptic terminals (Contreras-García et al., 2021).

In pharmacokinetics, most (66%) of levetiracetam is eliminated through the kidneys (Hovinga, 2001). No posology adjustment is needed for patients with hepatic impairment (Wright et al., 2013). Other advantages include rapid and almost complete absorption via oral (96%), low plasma protein binding (<10%), oral and intravenous formulation, and a safety profile with a high therapeutic index and low drug-to-drug interactions (Klitgaard et al., 1998; Wright et al., 2013).

Levetiracetam is frequently prescribed in BTRE patients, being one of the most widely used first-line ASM (Sánchez-Villalobos et al., 2021a). Numerous studies have shown the efficacy of levetiracetam in BTRE patients both in monotherapy (Dinapoli et al., 2009; Merrell et al., 2010; Rosati et al., 2010; Usery et al., 2010; Maschio et al., 2011b; De Groot et al., 2011; Bähr et al., 2012; Rossetti et al., 2014; Berntsson et al., 2018; Cardona et al., 2018; Casas Parera et al., 2019; Kerkhof et al., 2019; Ius et al., 2020; Solomons et al., 2020) and in polytherapy (Wagner et al., 2003; Maschio et al., 2006; Newton et al., 2006; Van Breemen et al., 2009; Haggiagi

TABLE 2 Commonly used antiepileptic medications in patients with brain tumor related epilepsy.

ASM	Mechanism of action	Drug-to-drug interactions	Strengths	Weaknesses
Levetiracetam	SV2a binder	None	-Pharmacokinetic advantages (rapid and high oral absorption, intravenous formulation, low plasma protein binding, high therapeutic index). -Wide experience of clinical use. -Potential anti-tumor effect.	-Psychiatric iatrogenic symptoms (depression, anxiety, psychosis and behavioral disturbances). -Requires dose adjustment in renal failure and dialysis.
Brivaracetam	SV2a binder	Not clinically significant (Weak inhibition of CYP2C19 <i>in vitro</i> studies)	-More selective than levetiracetam for SV2a protein. -Rapid crossing of the blood-brain barrier and iv formulation. -Fewer potential psychiatric effects than levetiracetam	-Adjustment required due to liver damage. -Less clinical experience than levetiracetam.
Lacosamide	SCB (slow inactivation)	None	-Pharmacokinetic strengths (low protein binding, no inhibition or induction of hepatic microsomal isoenzymes of importance, very low potential for drug-to-drug interactions, intravenous use, rapid up-titration). -Positive effect on neuropathic pain. -No adverse effects in neuropsychiatric sphere.	-Contraindicated in patients with second- and third-degree atrioventricular block -Other adverse effects: Dizziness, drowsiness, diplopia.
Carbamazepine	SCB (fast inactivation)	Strong CYP 450 enzyme inducer	-Extensive experience and efficiency in focal epilepsy. -Positive effect on neuropathic pain. -Mood stabilization.	-Potential increase in the metabolism of chemotherapeutic drugs. -Hyponatremia (less than oxcarbazepine and eslicarbazepine acetate). -Osteopenia/osteoporosis.
Oxcarbazepine	SCB (fast inactivation)	Mild enzyme inducer (moderate increase at >900 mg/d)	-Positive effect on neuropathic pain. -Mood stabilization.	-Hyponatremia. -Osteopenia/osteoporosis. -No IV formulation
Eslicarbazepine acetate	SCB (slow inactivation)	Mild enzyme inducer	-Single daily dose. -Positive effect on neuropathic pain. -Mood stabilization.	-Hyponatremia -No IV formulation
Lamotrigine	SCB (fast inactivation), calcium channel blocker	None	-Extensive experience and efficiency. -Mood stabilization. -Anti-migraine effect. -Synergism with valproate	-Allergic skin reactions -Slow up-titration -Insomnia -No IV formulation
Valproic acid	SCB, GABA potentiation	Strong enzyme inhibition	-Extensive experience and efficiency. -Mood stabilization. -Potential anti-tumor effect.	-High risk of teratogenicity. -Risk of thrombocytopenia/neutropenia (higher thrombocytopenia in those treated with temozolamide). -Other adverse effects: weight gain, hair loss, hirsutism, and tremor.

(Continued on following page)

TABLE 2 (Continued) Commonly used antiseizure medications in patients with brain tumor related epilepsy.

ASM	Mechanism of action	Drug-to-drug interactions	Strengths	Weaknesses
Zonisamide	SCB, calcium channel blockade, ↑ GABA _A r	None	-Single daily dosage. -Anti-migraine effect.	-Potential negative impact on cognition, weight loss, nephrolithiasis, psychiatric symptoms, metabolic acidosis (Not recommended in patients treated with temozolamide). -No IV formulation.
Topiramate	SCB, ↓ AMPA receptors, ↑ GABA _A r	Mild enzyme inducer (moderate increase at >200 mg/d) Inducer (CYP3A4), inhibitor (CYP2C19)	-Anti-migraine effect.	-Potential negative impact on cognition, weight loss, nephrolithiasis, metabolic acidosis (Not recommended in patients treated with temozolamide). -No IV formulation.
Pregabalin/ Gabapentine	Calcium channel α2δ-subunit blockers.	None	-Positive effect on neuropathic pain. -Anxiolytic effect.	-Weight gain. -Dizziness and somnolence. -Peripheral edema -No IV formulation
Perampanel	AMPA _A r antagonist	Mild enzyme induction (only at high doses)	-Positive impact on sleep architecture. -Potential anti-tumor effect.	-Psychiatric symptoms. -No IV formulation.

AMPA, alpha-amino-3-hydroxy-5-methyl-4-isoxazole propionic acid; CYP, cytochrome; GABA, gamma-aminobutyric acid; NMDA, N-methyl-D-aspartate; SCB, sodium channel blockers. (Kanner, 2016a; Goldstein and Feyissa, 2018; Löscher and Klein, 2021; Kanner and Bichi, 2022).

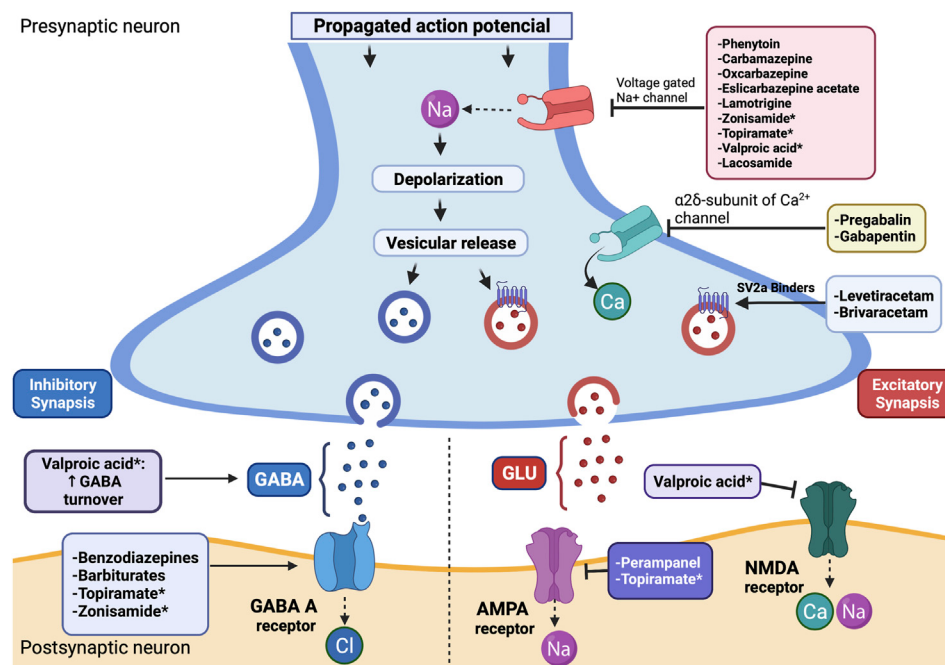

FIGURE 1

Scheme of the mechanism of action of antiseizure medications. *ASM with more than one proposed mechanism of action. Modified from (Löscher and Klein, 2021). Abbreviations: AMPA, alpha-amino-3-hydroxy-5-methyl-4-isoxazole propionic acid; GABA, gamma-aminobutyric acid; GLU, glutamate; NMDA, N-methyl-D-aspartate.

and Avila, 2019; Chonan et al., 2020; Rudà et al., 2020). In a recent systematic review (Bruin et al., 2021), patients with seizures secondary to grade II-IV gliomas treated with levetiracetam monotherapy had a 6-months seizure freedom rate of 39–96%, with a 6-months failure rate due to adverse effects and ineffectiveness of 1% and 10%, respectively.

As the main side effects, levetiracetam exhibits some relevant downsides, including psychiatric iatrogenic symptoms (7–25%) (Kanner and Bicchi, 2022), such as depression, anxiety, psychosis and behavioral disturbances (Dinkelacker et al., 2003; Dannaram et al., 2012; Lin et al., 2012; Chen et al., 2016; Thelengana et al., 2019). Moreover, patients in treatment with levetiracetam experience more frequent adverse psychiatric effects than those with the other ASMs (Weintraub et al., 2007). In addition, patients with frontal lobe tumors may be at increased risk of neuropsychiatric adverse effects with levetiracetam (Bedetti et al., 2017). Add-on treatment with pyridoxine for the control of levetiracetam-induced behavioral adverse effects might be considered in some patients (Marino et al., 2018; Dreischmeier et al., 2021).

Finally, epigenetic silencing of the MGMT enzyme by levetiracetam could lead to an “antitumor” effect, by increasing the temozolomide efficacy (Bobustuc et al., 2010; Kim et al., 2015). Moreover, a recent study suggests that the use of levetiracetam throughout standard chemoradiation protocol possibly improves the overall survival of patients with isocitrate dehydrogenase (IDH) wild-type glioblastoma (Pallud et al., 2021). However, other previous studies did not show any improvement in the survival of levetiracetam in patients with newly diagnosed glioblastoma (Happold et al., 2016). Thus, further studies are warranted in the future to clarify the potential survival improvement effect.

In summary, levetiracetam has been shown to be a safe and effective drug in BTRE patients, although neuropsychiatric effects should be monitored.

4.1.2 Brivaracetam

Brivaracetam is a selective, reversible, high-affinity ligand of SV2A (15–30 fold higher than levetiracetam) (de Biase et al., 2020). Pharmacokinetically, brivaracetam has the ability to rapidly cross the blood-brain barrier due to its lipophilicity, which is similar to that of benzodiazepines and higher than levetiracetam (Niespodziany et al., 2017). In addition, brivaracetam and levetiracetam, are useful for the treatment of status epilepticus (Santamarina et al., 2019), which makes them both an interesting option in emergency situations. Brivaracetam is extensively metabolized in the liver. Thus, its dose needs to be reduced in patients with liver damage regardless of the Child-Pugh score (de Biase et al., 2020). In contrast, brivaracetam does not induce or inhibit CYP enzymes or the known drug transport system, except for CYP2C19

(weakly inhibited *in vitro* studies). Thus, it has a low potential for clinically relevant drug interactions (de Biase et al., 2020).

To date, Maschio et al. have published the only retrospective study of BTRE-patients treated with brivaracetam as add-on therapy (n = 33). In that study, patients had a high responder rate (78.8%) with a mean follow-up of 10 months. The main cause of drug discontinuation was, again, psychiatric adverse effects (9%) (Maschio et al., 2020a). Although no specific clinical trials comparing psychiatric adverse effects between levetiracetam and brivaracetam are available to date, some studies in non-oncological population show slightly fewer psychiatric adverse effects with brivaracetam (Feyissa, 2019; Villanueva et al., 2019).

Finally, despite being a novel drug, brivaracetam could be considered as an option to be evaluated in BTRE patients, although further studies are needed to unveil both efficacy and tolerability in this population.

4.2 Sodium channel blockers

Sodium channel blockers (SCBs) are one of the main families of ASM. We will divide them into different groups: lacosamide, dibenzazepines and lamotrigine.

4.2.1 Lacosamide

Lacosamide is an ASM that selectively increases the slow inactivation of voltage-gated sodium channels, stabilizing the voltage-gated neuronal membranes. In addition, lacosamide appears to interact with collapsing-response mediator protein 2 (CRMP2), thereby enhancing neuronal plasticity (Kellinghaus, 2009). The main pharmacokinetic strengths of lacosamide are low protein binding (less than 15%), no inhibition or induction of several of the hepatic microsomal isoenzymes of importance (CYP2C19 and CYP3A4) to a clinically relevant degree and very low potential for drug-to-drug interactions (Sánchez-Villalobos et al., 2018). Another strength of lacosamide is the possibility of intravenous use in emergency situations requiring rapid up-titration, such as status epilepticus (Strzelczyk et al., 2017). Currently, several studies of lacosamide in polytherapy in BTRE patients have been published (Maschio et al., 2011a; Saria et al., 2013; Villanueva et al., 2016; Maschio et al., 2017b; Rudà et al., 2018; Rudà et al., 2020). The VIBES study, a prospective study (n = 93) that analyzed the efficacy and tolerability of lacosamide as add-on therapy in patients diagnosed of BTRE secondary to low-grade glioma (WHO grade I-II), showed at 6 months a ≥50% reduction in seizure frequency from baseline in 76.7% of patients and being 34.9% seizure-free. 4.3% of patients had drug effects leading to discontinuation (Rudà et al., 2020). Recently, the first retrospective study (n = 132) analyzing

the efficacy and tolerability of lacosamide in monotherapy in BTRE has been published, showing absence of seizures in 64.4% of patients after 3 months and 55% after 6 months, with a low dropout rate (1.5%) (Mo et al., 2022).

Regarding adverse effects, these are usually mild and dose-related, sometimes more evident after the morning peak dose, being dizziness and drowsiness the most frequent ones (Mo et al., 2022). On the contrary, it is contraindicated in patients with second and third-degree atrioventricular block. Lacosamide also has proven evidence in treating neuropathic and inflammatory pain in various animal models and observational studies in humans (Stöhr et al., 2006; Alcántara-Montero and Sánchez-Carnerero, 2016; Sánchez-Villalobos et al., 2018), while in the psychiatric sphere, it behaves as a fairly neutral drug (Kanner, 2016a). Finally, *in vitro* antineoplastic effect of lacosamide and brivaracetam in human glioma cells was recently reported (Rizzo et al., 2017).

4.2.2 Dibenzazepines

There are three available different drugs in the dibenzazepine family, from the oldest to the most recent: carbamazepine, oxcarbazepine and eslicarbazepine acetate.

According to their pharmacodynamics, carbamazepine and oxcarbazepine act by blocking the fast inactivation state of gated sodium channels, while eslicarbazepine acetate blocks sodium channel's slow inactivation. Regarding pharmacokinetics, the main issue is enzymatic induction, which is less pronounced for oxcarbazepine and eslicarbazepine acetate than for carbamazepine. However, carbamazepine shows lower risk of hyponatremia, and larger antiseizure effectiveness in comparative studies (Aledo-Serrano and Gil-Nagel, 2020). There is previous experience in BTRE-patients treated with carbamazepine (Warnke et al., 1997; Zaatreh et al., 2002; Zaatreh et al., 2003; Wick et al., 2005), oxcarbazepine (Maschio et al., 2009; 2012a) and more recently and to a more limited extent with eslicarbazepine acetate (Leslie et al., 2020; Zoccarato et al., 2021). A remarkable aspect of these drugs is that they can have a positive effect in the psychiatric sphere, for example, as mood stabilizers (Kanner, 2016a). Since carbamazepine, as well as phenytoin, are major enzyme inducers, they would not be recommended as first-line treatment in BTRE-patients.

4.2.3 Lamotrigine

Lamotrigine is a first-line ASM for the treatment of focal epilepsy, without enzyme induction features (Perucca and Tomson, 2011). Among its main disadvantages, the need for slow titration and the risk of allergic reactions, mainly skin-related but potentially severe, are of notice, along with the interaction with valproate, which may influence a rigorous dose monitoring (Bruin et al., 2021). This may make lamotrigine an unsuitable starting option in BTRE-patients

who needs rapid treatment. With good pharmacokinetics and adverse effects profile, lamotrigine might be a good option in other clinical scenarios.

4.3 Valproic acid

The mechanisms of action of valproic acid are not yet fully understood, but its effect on the synthesis and release of γ -aminobutyric acid (GABA) is important, as it increases the effect of GABA in certain brain regions. In addition, the effect on the N-methyl-D-aspartate (NMDA) receptor appears to play an important role in its anti-seizure effect. Pharmacokinetically, the oral bioavailability rate of valproate is close to 100% and approximately 85–95% of the absorbed valproate dose is bound to plasma proteins. In patients with renal insufficiency, chronic hepatic insufficiency or elderly patients, the protein-bound portion is reduced (Baumgartner and Elger, 2020). One of the main problems with valproate is that it inhibits multiple components of CYP system. This might lead to decreased metabolism of some chemotherapeutic agents, increasing their toxicity. Regarding the current evidence, valproate is one of the most historically prescribed ASMs in epilepsy. It is a broad-spectrum ASM that has been used for decades. It is effective in the treatment of focal epilepsies as well as in all types of generalized epilepsy. Similarly, there is extensive experience with the use of valproate in BTRE-patients, both in monotherapy and in polytherapy (Zaatreh et al., 2002; Zaatreh et al., 2003; Wick et al., 2005; Van Breemen et al., 2009; Simó et al., 2012; You et al., 2012; Kerkhof et al., 2013; Yuan et al., 2013).

The most common side effects include weight gain, gastrointestinal complaints, hair loss, hirsutism, and tremor. However, one of the most relevant is thrombocytopenia (12–18% of treated individuals), with advanced age, female sex and high doses of the drug as main risk factors. In addition, the administration of valproate combined with nitrosoureas, etoposide and cisplatin increases bone marrow toxicity, as well as the combination with temozolomide is associated with an increased risk of thrombocytopenia and neutropenia (Bourg et al., 2001; Simó et al., 2012; Bruna et al., 2013).

Finally, it is noteworthy that valproate is associated with increased survival in several observational studies, when administered during chemoradiation therapy in patients with glioblastoma (Weller et al., 2011; Kerkhof et al., 2013; Krauze et al., 2015). Proposed mechanisms would involve increased bioavailability of temozolomide or the histone deacetylase inhibitory activity of valproate, with subsequent sensitization of glioblastoma cells to chemoradiation (Weller et al., 2011; Krauze et al., 2015). However, recently Happold et al. (2016) performed a pooled analysis of the survival association of ASM use at the initiation of chemoradiotherapy with temozolomide

($n = 1.869$ within four randomized clinical trials) in newly diagnosed glioblastoma, with no survival improvement among patients treated with valproate (and/or levetiracetam) (Happold et al., 2016).

4.4 Others

4.4.1 Calcium channel $\alpha 2\delta$ -subunit blockers

Pregabalin and gabapentin are $\alpha 2\delta$ -subunit of calcium channel blockers. Although these drugs were initially used for the treatment of seizures, they are now more commonly used for the treatment of neuropathic pain. Nevertheless, pregabalin could represent a valid alternative as add-on therapy in BTRE patients, especially in those with comorbidities such as neuropathic pain or anxiety (Maschio et al., 2012b; Rossetti et al., 2014).

4.4.2 Perampanel

Perampanel is a highly selective, noncompetitive, α -amino-3-hydroxy-5-methyl-4-isoxazole propionic acid (AMPA)-type glutamate receptor antagonist. Although it is a relatively novel ASM, some studies have already demonstrated its efficacy as an add-on therapy in BTRE patients (Vecht et al., 2017; Izumoto et al., 2018; Maschio et al., 2019; Maschio et al., 2020b; Chonan et al., 2020). Perampanel presents weak enzyme induction at high doses and require a single daily dose. Additionally, some studies show a positive impact on sleep architecture, as well as relevant side effects in the neuropsychiatric sphere in a subgroup of patients (Kanner, 2016a; Rocamora et al., 2020). Finally, recently some *in-vitro* studies have shown a pro-apoptotic effect of perampanel in human glioblastoma cell lines when used alone, possibly due to increased GluR2/3 expression, as well as a possible synergistic effect when used in combination with temozolamide (Salmaggi et al., 2021).

4.4.3 Topiramate and zonisamide

Topiramate and zonisamide bind to sodium channels and voltage-sensitive calcium channels. Both have been previously used in BTRE-patients and do not present clinically significant enzyme induction features, being an alternative in this patient population (Maschio et al., 2008, 2017a; Lu et al., 2009). Zonisamide has among its advantages a single daily dosage and minimal drug-drug interaction. Among down-sides for both drugs, intravenous formulation is not available, and they show side effects with potential negative impact on cognition and weight loss (Goldstein and Feyissa, 2018). Finally, these drugs are not recommended in patients with glioblastoma and/or high-grade astrocytoma, given their potential side effect with metabolic acidosis and therefore interaction with temozolamide (Grupo Español de Investigación en Neurooncología, 2021).

5 Considerations according to particular situations

5.1 Elderly patients

Incidence rate of glioblastoma among elderly patients (aged 70 years or older) is 17.5 per 100,000 person-years, representing a relative risk of 3–4 times compared to young adults (Minniti et al., 2019). Therefore, it is interesting to address some of the particularities of ASM in this population. Aging is accompanied by several physiological changes, which affect both the ASM pharmacokinetic and pharmacodynamic characteristics. On the one hand, since renal clearance decreases with aging, the doses of ASMs should be adjusted with renal function. On the other hand, since liver function progressively decreases with aging, the consequent reduction in serum albumin could lead to an elevation of the free fraction of some ASM, potentially increasing the risk of adverse effects. Therefore, liver function should be closely monitored in the elderly patient treated with ASMs (Italiano and Perucca, 2013). Classical ASMs such as phenytoin, carbamazepine, or phenobarbital with a higher enzyme induction profile could reduce plasma concentrations not only of antineoplastic drugs, but also with other drugs commonly taken by elderly patients, such as anticoagulants, antidepressants or antimicrobials (Seo et al., 2020). Likewise, valproate, with an enzyme inhibitor effect, could increase the serum concentrations of some of them, or in the case of some antineoplastic drugs such as temozolamide, increase the hematological toxicity (Simó et al., 2012). And finally, the impact of the ASM on cognition should also be taken into account with phenytoin, topiramate or zonisamide, being some of the ASM that can produce cognition impairment in elderly patients (Seo et al., 2020).

5.2 Epilepsy and pregnancy

The possibility of gestation in a woman with BTRE adds a new dimension to the challenge of choosing and subsequently managing ASMs. The risks associated with the use of ASMs during pregnancy are a major concern for all women of childbearing age with epilepsy. Indeed, both the potential adverse effects of ASMs on fetus development, and the effects of uncontrolled seizures on fetus and mother must be considered. In this scenario, seizure control prior to pregnancy represents the most important factor in predicting seizure control during pregnancy (Tomson et al., 2019). Valproate is associated with the highest risks of malformations, as well as adverse cognitive and behavioral outcomes, and should not be used as first line whenever possible in childbearing age women. The risk of major congenital malformations is dose-dependent for valproate and is probably also dose-dependent for other ASMs. Topiramate presents

intermediate risk of malformation in specific organs. In contrast, lamotrigine and levetiracetam are associated with the lowest risks of malformations (Tomson et al., 2019). Prior to conception, it would be advisable a careful planning, both for the choice of an optimal ASM with little/no teratogenic potential, as well as for its dosage adjustment, and the initiation of folic acid supplementation prior to conception. During pregnancy, if the woman is taking an ASM that presents substantial changes in clearance (e.g. lamotrigine, levetiracetam and oxcarbazepine), monitoring of the drug level during pregnancy is recommended. Finally, several studies showed no adverse effects of breastfeeding when taking ASMs, therefore breastfeeding would be advisable (Tomson et al., 2019).

5.3 Neuropsychiatric comorbidities

Neuropsychiatric comorbidity is a particularly relevant aspect for both patients with epilepsy and brain tumors. Previously, a prevalence of neuropsychiatric disorders of 25–50% has been estimated among people with epilepsy (Lin et al., 2012), while a recent meta-analysis evidenced a prevalence of any mood disorder of 38.2% in oncology patients (Mitchell et al., 2011). Other studies have observed that up to two-thirds of patients with cancer and depression concomitantly present with anxiety symptoms (Smith, 2015). In neuro-oncological patients, especially with frontal-located tumors, prefrontal symptoms such as apathy, irritability, behavioral changes, or irascibility, should be closely evaluated. Moreover, neuropsychiatric comorbidity shows a relevant negative impact on the patient quality of life. It may be aggravated by some of the ASM used to treat BTRE-patients. Therefore, the ASM choice is highly impactful in this specific population.

5.4 Sudden unexpected death in epilepsy

Another important aspect to consider in BTRE-patients is sudden unexpected death in epilepsy (SUDEP). Nowadays, it is known that people with epilepsy have an increased risk of mortality compared to the general population, being higher in the first years of the disease, especially in those who are not treated with ASM (Hrabok et al., 2021; Kløvgaard et al., 2021). Other aspects that increase the risk of SUDEP are lack of adherence to treatment and poor seizure control, particularly when bilateral tonic-clonic seizures during sleep are present. Close monitoring and sleep video-EEG studies are mandatory to assess this relevant issue (DeGiorgio et al., 2019; Hrabok et al., 2021). Additionally, in patients at high risk of SUDEP, it is advisable to inform and empower both patient and family about the risk factors and ways to prevent it (Gutiérrez-Viedma et al., 2019).

5.5 Glioneural tumors

Glioneural neoplasms, such as disembryoplastic neuroepithelial tumors (DNETs) and gangliogliomas, constitute a specific group of tumors, as they represent highly epileptogenic developmental lesions characterized clinically by early onset of seizures and a tendency to drug resistance (Ertürk Çetin et al., 2017). The frequency of seizures reaches to almost 100% with DNETs and 80–90% with gangliogliomas (van Breemen et al., 2007). They are part of the group of “low-grade epilepsy-associated tumors” (LEATs). LEATs are a specific group of tumors strongly associated with epilepsy. Their characteristics include early-onset drug-resistant epilepsy, slow growth rate, neocortical localization, and temporal lobe predominance (Blümcke et al., 2016). Although DNET may be associated with focal cortical dysplasia, the impact of this on epileptogenicity is still unclear (Bonney et al., 2016). Generally, surgical resection is the corner stone of seizure management for patients with glioneuronal tumors (Krauze et al., 2015). Early surgical intervention and total macroscopic resection represent critically important factors in achieving seizure freedom and thus improving quality of life (Englot et al., 2012b).

6 Prognostic factors for seizure control in BTRE patients

There are several factors that may facilitate ASM resistance and prognosis in terms of seizure control. Thus, glioneural tumors (DNET and ganglioglioma) present highest rates of drug resistance. Among the main prognostic factors for seizure control after surgery are shorter duration of epilepsy (less than 1 year) and gross total resection (over subtotal lesionectomy) (Englot et al., 2012). In the case of low grade glial tumors, despite ASMs, approximately one-half of patients may be preoperatively drug-resistant with BTRE. Among some of the factors previously described, insular and/or parietal location of tumor lesions, history of epileptic seizure at diagnosis, and tumor within functional areas are factors associated with drug-resistant seizures (Pallud et al., 2014). Regarding treatment, the extent of resection was associated with improvement in post-treatment seizure control. (You et al., 2012; Pallud et al., 2014). Regarding high-grade gliomas, some works have highlighted that prolonged seizure control is associated with a better Karnofsky performance score, whereas uncontrolled preoperative seizures and parietal lobe involvement would be negative prognostic factors (Kerckhof et al., 2013).

7 Conclusion

The choice of the ASM in BTRE-patients is a complex decision determined by many factors. These include pharmacokinetic and pharmacodynamic characteristics, tolerability, efficacy, patient

comorbidities, galenic formulations or clinician's experience, among others. The choice of monotherapy versus polytherapy could be an optimal option to consider, given the minimization of pharmacological interactions. Subsequently, in case of failure to control epilepsy, a rational polytherapy with pharmacodynamic synergies could be an interesting option to consider. In general, ASMs with no (or less) hepatic enzyme induction or inhibition capacity such as levetiracetam, lacosamide, brivaracetam or perampanel would be preferable options to classical ASM given their greater drug-to-drug interactions. Some of the special situations to be considered would be patients with psychiatric comorbidity, elderly patients and women with reproductive desires or pregnancy. Finally, more studies will be needed to establish more optimal decisions on when, with what and until when to maintain ASMs in BTRE-patients.

Author contributions

JS-V: conceptualization, investigation, literature retrieval, writing—original draft and editing. AA-S: conceptualization,

writing-review and supervision. IV-M and MFS: writing-review and supervision. MA: editing and supervision. All authors contributed to the article and approved the submitted version.

Conflict of interest

The authors declare that the research was conducted in the absence of any commercial or financial relationships that could be construed as a potential conflict of interest.

Publisher's note

All claims expressed in this article are solely those of the authors and do not necessarily represent those of their affiliated organizations, or those of the publisher, the editors and the reviewers. Any product that may be evaluated in this article, or claim that may be made by its manufacturer, is not guaranteed or endorsed by the publisher.

References

- Alcántara-Montero, A., and Sánchez-Carnerero, C. I. (2016). Lacosamide and neuropathic pain, a review. *Rev. Neurol.* 62, 223–229. doi:10.33588/rn.6205.2015498
- Aledo-Serrano, A., and Gil-Nagel, A. (2020). "Anticonvulsant agents: Carbamazepine, oxcarbazepine, and eslicarbazepine acetate," in *NeuroPsychopharmacotherapy*. Editors R. Peter, L. Gerd, T. Nagatsu, W. Le, and R. Christian (Manhattan, New York: springerlink). doi:10.1007/978-3-319-56015-1
- Bähr, O., Hermisson, M., Rona, S., Rieger, J., Nussbaum, S., Körtvelyessy, P., et al. (2012). Intravenous and oral levetiracetam in patients with a suspected primary brain tumor and symptomatic seizures undergoing neurosurgery: The HELLO trial. *Acta Neurochir.* 154, 229–235. doi:10.1007/S00701-011-1144-9
- Baumgartner, T. R., and Elger, C. E. (2020). "Anti-convulsant agents: Valproic acid," in *NeuroPsychopharmacotherapy*. Editors R. Peter, L. Gerd, T. Nagatsu, W. Le, and R. Christian (Manhattan, New York: springerlink), 1–9. doi:10.1007/978-3-319-56015-1_309-1
- Bedetti, C., Romoli, M., Maschio, M., Di Bonaventura, C., Nardi Cesarini, E., Eusebi, P., et al. (2017). Neuropsychiatric adverse events of antiepileptic drugs in brain tumour-related epilepsy: An Italian multicentre prospective observational study. *Eur. J. Neurol.* 24, 1283–1289. doi:10.1111/ene.13375
- Beltrán-Corbellini, Á., Aledo-Serrano, Á., Möller, R. S., Pérez-Palma, E., García-Morales, I., Toledano, R., et al. (2022). Epilepsy genetics and precision medicine in adults: A new landscape for developmental and epileptic encephalopathies. *Front. Neurol.* 13, 777115. doi:10.3389/FNEUR.2022.777115
- Berntsson, S. G., Merrell, R. T., Amirian, E. S., Armstrong, G. N., Lachance, D., Smits, A., et al. (2018). Glioma-related seizures in relation to histopathological subtypes: A report from the glioma international case-control study. *J. Neurol.* 265, 1432–1442. doi:10.1007/S00415-018-8857-0
- Bobustuc, G. C., Baker, C. H., Limaye, A., Jenkins, W. D., Pearl, G., Avgeropoulos, N. G., et al. (2018). Levetiracetam enhances p53-mediated MGMT inhibition and sensitizes glioblastoma cells to temozolomide. *Neuro. Oncol.* 12, 917–927. doi:10.1093/NEUONC/NOQ044
- Bonney, P. A., Boettcher, L. B., Conner, A. K., Glenn, C. A., Briggs, R. G., Santucci, J. A., et al. (2016). Review of seizure outcomes after surgical resection of dysembryoplastic neuroepithelial tumors. *J. Neurooncol.* 126, 1–10. doi:10.1007/S11060-015-1961-4
- Bourg, V., Lebrun, C., Chichmanian, R. M., Thomas, P., and Frenay, M. (2001). Nitroso-urea-cisplatin-based chemotherapy associated with valproate: Increase of haematologic toxicity. *Ann. Oncol.* 12, 217–219. doi:10.1023/A:1008331708395
- Bruin, De, Van Der Meer, P. B., Dirven, L., Taphoorn, M. J. B., and Koekkoek, J. A. F. (2021). Efficacy of antiepileptic drugs in glioma patients with epilepsy: A systematic review. *Neurooncol. Pract.* 8, 501–517. doi:10.1093/nop/npab030
- Bruna, J., Miró, J., and Velasco, R. (2013). Epilepsy in glioblastoma patients: Basic mechanisms and current problems in treatment. *Expert Rev. Clin. Pharmacol.* 6, 333–344. doi:10.1586/ECP.13.12
- Cardona, A. F., Rojas, L., Wills, B., Bernal, L., Ruiz-Patiño, A., Arrieta, O., et al. (2018). Efficacy and safety of Levetiracetam vs. other antiepileptic drugs in Hispanic patients with glioblastoma. *J. Neurooncol.* 136, 363–371. doi:10.1007/S11060-017-2660-0
- Casas Parera, I., Roffo, G., Maria, A., Báez, A., Quintans, F., Castellanos Oropeza, P., et al. (2019). Characterization of seizures (ilae 1981 and 2017 classifications) and their response to treatment in a cohort of patients with glial tumors: A prospective single center study. *eNeurologicalSci* 14, 51–55. doi:10.1016/J.ENSCI.2018.12.006
- Chen, D. Y., Chen, C. C., Crawford, J. R., and Wang, S. G. (2018). Tumor-related epilepsy: Epidemiology, pathogenesis and management. *J. Neurooncol.* 139, 13–21. doi:10.1007/s11060-018-2862-0
- Chen, Z., Lusicic, A., O'Brien, T. J., Velakoulis, D., Adams, S. J., and Kwan, P. (2016). Psychotic disorders induced by antiepileptic drugs in people with epilepsy. *Brain* 139, 2668–2678. doi:10.1093/brain/aww196
- Chonan, M., Saito, R., Kanamori, M., Osawa, S. I., Watanabe, M., Suzuki, H., et al. (2020). Experience of low dose perampanel to add-on in glioma patients with levetiracetam-uncontrollable epilepsy. *Neurol. Med. Chir.* 60, 37–44. doi:10.2176/NMC.OA.2018-0245
- Contreras-García, I. J., Gómez-Lira, G., Phillips-Farfán, B. V., Pichardo-Macías, L. A., García-Cruz, M. E., Chávez-Pacheco, J. L., et al. (2021). Synaptic vesicle protein 2a expression in glutamatergic terminals is associated with the response to levetiracetam treatment. *Brain Sci.* 11, 531. doi:10.3390/brainsci11050531
- Dannaram, S., Borra, D., Pulluri, M., Jindal, P., and Sharma, A. (2012). Levetiracetam-induced acute psychotic episode. *Innov. Clin. Neurosci.* 9, 10–12. Available at: <http://www.ncbi.nlm.nih.gov/pubmed/23198271> (Accessed November 21, 2020).
- de Biase, S., Gigli, G. L., and Valente, M. (2020). Brivaracetam for the treatment of focal-onset seizures: Pharmacokinetic and pharmacodynamic evaluations. *Expert Opin. Drug Metab. Toxicol.* 16, 853–863. doi:10.1080/17425255.2020.1813277

- De Groot, M., Aronica, E., Heimans, J. J., and Reijneveld, J. C. (2011). Synaptic vesicle protein 2A predicts response to levetiracetam in patients with glioma. *Neurology* 77, 532–539. doi:10.1212/WNL.0B013E318228C110
- DeGiorgio, C. M., Curtis, A., Hertling, D., and Moseley, B. D. (2019). Sudden unexpected death in epilepsy: Risk factors, biomarkers, and prevention. *Acta Neurol. Scand.* 139, 220–230. doi:10.1111/ANE.13049
- Dinapoli, L., Maschio, M., Jandolo, B., Fabi, A., Pace, A., Sperati, F., et al. (2009). Quality of life and seizure control in patients with brain tumor-related epilepsy treated with levetiracetam monotherapy: Preliminary data of an open-label study. *Neurol. Sci.* 30, 353–359. doi:10.1007/S10072-009-0087-X
- Dinkelacker, V., Dietl, T., Widman, G., Lengler, U., and Elger, C. E. (2003). Aggressive behavior of epilepsy patients in the course of levetiracetam add-on therapy: Report of 33 mild to severe cases. *Epilepsy Behav.* 4, 537–547. doi:10.1016/j.yebeh.2003.07.008
- Dreichsmeier, E., Zuloaga, A., Kotloski, R. J., Karasov, A. O., and Gidal, B. E. (2021). Levetiracetam-associated irritability and potential role of vitamin B6 use in veterans with epilepsy. *Epilepsy Behav. Rep.* 16, 100452. doi:10.1016/j.EBR.2021.100452
- Englot, D. J., Chang, E. F., and Vecht, C. J. (2016a). Epilepsy and brain tumors. *Handb. Clin. Neurol.* 134, 267–285. doi:10.1016/B978-0-12-802997-8.00016-5
- Englot, D. J., Magill, S. T., Han, S. J., Chang, E. F., Berger, M. S., and McDermott, M. W. (2016b). Seizures in supratentorial meningioma: A systematic review and meta-analysis. *J. Neurosurg.* 124, 1552–1561. doi:10.3171/2015.4.JNS142742
- Ertürk Çetin, Ö., İşler, C., Uzan, M., and Özkara, Ç. (2017). Epilepsy-related brain tumors. *Seizure* 44, 93–97. doi:10.1016/j.seizure.2016.12.012
- Feyissa, A. M. (2019). Brivaracetam in the treatment of epilepsy: A review of clinical trial data. *Neuropsychiatr. Dis. Treat.* 15, 2587–2600. doi:10.2147/NDT.S143548
- Fox, J., Ajinkya, S., Houston, P., Lindhorst, S., Cachia, D., Olar, A., et al. (2019). Seizures in patients with primary central nervous system lymphoma: Prevalence and associated features. *J. Neurol. Sci.* 400, 34–38. doi:10.1016/j.JNS.2019.03.011
- Glantz, M. J., Cole, B. F., Forsyth, P. A., Recht, L. D., Wen, P. Y., Chamberlain, M. C., et al. (2000). Practice parameter: Anticonvulsant prophylaxis in patients with newly diagnosed brain tumors: Report of the quality standards subcommittee of the American academy of Neurology. *Neurology* 54, 1886–1893. doi:10.1212/WNL.54.10.1886
- Goldstein, E. D., and Feyissa, A. M. (2018). Brain tumor related-epilepsy. *Neurol. Neurochir. Pol.* 52, 436–447. doi:10.1016/j.pjnns.2018.06.001
- Greenhalgh, J., Weston, J., Dundar, Y., Nevitt, S. J., and Marson, A. G. (2020). Antiepileptic drugs as prophylaxis for postcraniotomy seizures. *Cochrane Database Syst. Rev.* 4, CD007286. doi:10.1002/14651858.CD007286.PUB52020
- Grupo Español de Investigación en Neurooncología (2021). Manejo y tratamiento de crisis epilépticas en pacientes con tumores cerebrales y cánceres sistémicos, 1–9.
- Gutiérrez-Viedma, A., Sanz-Graciani, I., Romeral-Jiménez, M., Parejo-Carbonell, B., Serrano-García, I., Cuadrado, M. L., et al. (2019). Patients' knowledge on epilepsy and SUDEP improves after a semi-structured health interview. *Epilepsy Behav.* 99, 106467. doi:10.1016/j.YEbeh.2019.106467
- Haggiagi, A., and Avila, E. K. (2019). Seizure response to temozolomide chemotherapy in patients with WHO grade II oligodendroglioma: A single-institution descriptive study. *Neurooncol. Pract.* 6, 203–208. doi:10.1093/NOP/NPY029
- Happold, C., Gorlia, T., Chinot, O., Gilbert, M. R., Nabors, L. B., Wick, W., et al. (2016). Does valproic acid or levetiracetam improve survival in glioblastoma? A pooled analysis of prospective clinical trials in newly diagnosed glioblastoma. *J. Clin. Oncol.* 34, 731–739. doi:10.1200/JCO.2015.63.6563
- Hovinga, C. A. (2001). Levetiracetam: A novel antiepileptic drug. *Pharmacotherapy* 21, 1375–1388. doi:10.1592/phco.21.17.1375.34432
- Hrabok, M., Engbers, J. D. T., Wiebe, S., Sajobi, T. T., Subota, A., Almohawes, A., et al. (2021). Primary care electronic medical records can be used to predict risk and identify potentially modifiable factors for early and late death in adult onset epilepsy. *Epilepsia* 62, 51–60. doi:10.1111/EPI.16738
- Italiano, D., and Perucca, E. (2013). Clinical pharmacokinetics of new-generation antiepileptic drugs at the extremes of age: An update. *Clin. Pharmacokinet.* 52, 627–645. doi:10.1007/S40262-013-0067-4
- Iuchi, T., Hasegawa, Y., Kawasaki, K., and Sakaida, T. (2015). Epilepsy in patients with gliomas: Incidence and control of seizures. *J. Clin. Neurosci.* 22, 87–91. doi:10.1016/j.jocn.2014.05.036
- Ius, T., Pauleto, G., Tomasino, B., Maieron, M., Budai, R., Isola, M., et al. (2020). Predictors of postoperative seizure outcome in low grade glioma: From volumetric analysis to molecular stratification. *Cancers (Basel)* 12, E397. doi:10.3390/CANCERS12020397
- Izumoto, S., Miyauchi, M., Tasaki, T., Okuda, T., Nakagawa, N., Nakano, N., et al. (2018). Seizures and tumor progression in glioma patients with uncontrollable epilepsy treated with perampanel. *Anticancer Res.* 38, 4361–4366. doi:10.21873/ANTICANCER.12737
- Kanner, A. M. (2016a). Management of psychiatric and neurological comorbidities in epilepsy. *Nat. Rev. Neurol.* 12, 106–116. doi:10.1038/nrneurol.2015.243
- Kanner, A. M., and Bicchi, M. M. (2022). Antiseizure medications for adults with epilepsy: A review. *JAMA* 327, 1269–1281. doi:10.1001/JAMA.2022.3880
- Kellinghaus, C. (2009). Lacosamide as treatment for partial epilepsy: Mechanisms of action, pharmacology, effects, and safety. *Ther. Clin. Risk Manag.* 5, 757. doi:10.2147/tcrm.s5189
- Kerkhof, M., Dielemans, J. C. M., Breemen, Van, Melanie, S., Zwinkels, H., Walchenbach, R., et al. (2013). Effect of valproic acid on seizure control and on survival in patients with glioblastoma multiforme. *Neuro. Oncol.* 15, 961–967. doi:10.1093/NEUONC/NOT057
- Kerkhof, M., Koekkoek, J. A. F., Vos, M. J., van den Bent, M. J., Taal, W., Postma, T. J., et al. (2019). Withdrawal of antiepileptic drugs in patients with low grade and anaplastic glioma after long-term seizure freedom: A prospective observational study. *J. Neurooncol.* 142, 463–470. doi:10.1007/S11060-019-03117-Y
- Kim, Y. H., Kim, T., Joo, J. D., Han, J. H., Kim, Y. J., Kim, I. A., et al. (2015). Survival benefit of levetiracetam in patients treated with concomitant chemoradiotherapy and adjuvant chemotherapy with temozolomide for glioblastoma multiforme. *Cancer* 121, 2926–2932. doi:10.1002/CNCR.29439
- Klitgaard, H., Matagne, A., Gobert, J., and Wülfert, E. (1998). Evidence for a unique profile of levetiracetam in rodent models of seizures and epilepsy. *Eur. J. Pharmacol.* 353, 191–206. doi:10.1016/S0014-2999(98)00410-5
- Kløvgaard, M., Lynge, T. H., Tsiropoulos, I., Uldall, P. V., Banner, J., Winkel, B. G., et al. (2021). Sudden unexpected death in epilepsy in persons younger than 50 years: A retrospective nationwide cohort study in Denmark. *Epilepsia* 62, 2405–2415. doi:10.1111/EPI.17037
- Krauze, A. V., Myrehaug, S. D., Chang, M. G., Holdford, D. J., Smith, S., Shih, J., et al. (2021). A phase 2 study of concurrent radiation therapy, temozolomide, and the histone deacetylase inhibitor valproic acid for patients with glioblastoma. *Int. J. Radiat. Oncol. Biol. Phys.* 92, 986–992. doi:10.1016/j.IJROBP.2015.04.038
- Kuijlen, J. M., Teernstra, O. P., Kessels, A. G., Herpers, M. J., and Beuls, E. A. (1996). Effectiveness of antiepileptic prophylaxis used with supratentorial craniotomies: A meta-analysis. *Seizure* 5, 291–298. doi:10.1016/S1059-1311(96)80023-9
- Lee, J. W., Wen, P. Y., Hurwitz, S., Black, P., Kesari, S., Drappatz, J., et al. (2010). Morphological characteristics of brain tumors causing seizures. *Arch. Neurol.* 67, 336–342. doi:10.1001/archneurol.2010.2
- Leslie, T. K., Brückner, L., Chawla, S., and Brackenbury, W. J. (2020). Inhibitory effect of eslicarbapazine acetate and S-lincarbazepine on Nav1.5 channels. *Front. Pharmacol.* 11, 555047. doi:10.3389/fphar.2020.555047.2020.555047/BIBTEX
- Lin, J. J., Mula, M., and Hermann, B. P. (2012). Uncovering the neurobehavioural comorbidities of epilepsy over the lifespan. *Lancet* 380, 1180–1192. doi:10.1016/S0140-6736(12)61455-X
- Löscher, W., and Klein, P. (2021). The pharmacology and clinical efficacy of antiseizure medications: From bromide salts to cenobamate and beyond. *CNS Drugs* 35, 935–963. doi:10.1007/S40263-021-00827-8
- Lu, Y., Yu, W., and Wang, X. (2009). Efficacy of topiramate in adult patients with symptomatic epilepsy: An open-label, long-term, retrospective observation. *CNS Drugs* 23, 351–359. doi:10.2165/00023210-200923040-00006
- Lynch, B. A., Lambeng, N., Nocka, K., Kinsel-Hammes, P., Bajjalieh, S. M., Matagne, A., et al. (2004). The synaptic vesicle protein SV2A is the binding site for the antiepileptic drug levetiracetam. *Proc. Natl. Acad. Sci. U. S. A.* 101, 9861–9866. doi:10.1073/pnas.0308208101
- Marino, S., Vitaliti, G., Marino, S. D., Pavone, P., Provvidenti, S., Romano, C., et al. (2018). Pyridoxine add-on treatment for the control of behavioral adverse effects induced by levetiracetam in children: A case-control prospective study. *Ann. Pharmacother.* 52, 645–649. doi:10.1177/1060028018759637
- Maschio, M. (2012). Brain tumor-related epilepsy. *Curr. Neuropharmacol.* 10, 124–133. doi:10.2174/157015912800604470
- Maschio, M., Albani, F., Baruzzi, A., Zarabla, A., Dinapoli, L., Pace, A., et al. (2006). Levetiracetam therapy in patients with brain tumour and epilepsy. *J. Neurooncol.* 80, 97–100. doi:10.1007/s11060-006-9162-9
- Maschio, M., Dinapoli, L., Mingoia, M., Sperati, F., Pace, A., Pompili, A., et al. (2011a). Lacosamide as add-on in brain tumor-related epilepsy: Preliminary report on efficacy and tolerability. *J. Neurol.* 258, 2100–2104. doi:10.1007/s00415-011-6132-8
- Maschio, M., Dinapoli, L., Sperati, F., Fabi, A., Pace, A., Vidiri, A., et al. (2012a). Oxcarbazepine monotherapy in patients with brain tumor-related epilepsy: Open-label pilot study for assessing the efficacy, tolerability and impact on quality of life. *J. Neurooncol.* 106, 651–656. doi:10.1007/S11060-011-0689-Z

- Maschio, M., Dinapoli, L., Sperati, F., Pace, A., Fabi, A., Vidiri, A., et al. (2012b). Effect of pregabalin add-on treatment on seizure control, quality of life, and anxiety in patients with brain tumour-related epilepsy: A pilot study. *Epileptic Disord.* 14, 388–397. doi:10.1684/EPD.2012.0542
- Maschio, M., Dinapoli, L., Sperati, F., Pace, A., Fabi, A., Vidiri, A., et al. (2011b). Levetiracetam monotherapy in patients with brain tumor-related epilepsy: Seizure control, safety, and quality of life. *J. Neurooncol.* 104, 205–214. doi:10.1007/S11060-010-0460-X
- Maschio, M., Dinapoli, L., Vidiri, A., Pace, A., Fabi, A., Pompili, A., et al. (2009). The role side effects play in the choice of antiepileptic therapy in brain tumor-related epilepsy: A comparative study on traditional antiepileptic drugs versus oxcarbazepine. *J. Exp. Clin. Cancer Res.* 28, 60. doi:10.1186/1756-9966-28-60
- Maschio, M., Dinapoli, L., Zarabla, A., Maialetti, A., Giannarelli, D., Fabi, A., et al. (2017a). Zonisamide in brain tumor-related epilepsy: An observational pilot study. *Clin. Neuropharmacol.* 40, 113–119. doi:10.1097/WNF.0000000000000218
- Maschio, M., Dinapoli, L., Zarabla, A., Pompili, A., Carapella, C. M., Pace, A., et al. (2008). Outcome and tolerability of topiramate in brain tumor associated epilepsy. *J. Neurooncol.* 86, 61–70. doi:10.1007/S11060-007-9430-3
- Maschio, M., Maialetti, A., Mocellini, C., Domina, E., Pauletto, G., Costa, C., et al. (2020a). Effect of brivaracetam on efficacy and tolerability in patients with brain tumor-related epilepsy: A retrospective multicenter study. *Front. Neurol.* 11, 813–817. doi:10.3389/fneur.2020.00813
- Maschio, M., Pauletto, G., Zarabla, A., Maialetti, A., Lus, T., Villani, V., et al. (2019). Perampanel in patients with brain tumor-related epilepsy in real-life clinical practice: A retrospective analysis. *Int. J. Neurosci.* 129, 593–597. doi:10.1080/00207454.2018.1555160
- Maschio, M., Zarabla, A., Maialetti, A., Fabi, A., Vidiri, A., Villani, V., et al. (2017b). Quality of life, mood and seizure control in patients with brain tumor related epilepsy treated with lacosamide as add-on therapy: A prospective explorative study with a historical control group. *Epilepsy Behav.* 73, 83–89. doi:10.1016/j.yebeh.2017.05.031
- Maschio, M., Zarabla, A., Maialetti, A., Giannarelli, D., Koudriavtseva, T., Villani, V., et al. (2020b). Perampanel in brain tumor-related epilepsy: Observational pilot study. *Brain Behav.* 10, e01612. doi:10.1002/BRB3.1612
- Merrell, R. T., Anderson, S. K., Meyer, F. B., and Lachance, D. H. (2010). Seizures in patients with glioma treated with phenytoin and levetiracetam. *J. Neurosurg.* 113, 1176–1181. doi:10.3171/2010.5.JNS091367
- Michelucci, R., Pasini, E., Meletti, S., Fallica, E., Rizzi, R., Florindo, I., et al. (2013). Epilepsy in primary cerebral tumors: The characteristics of epilepsy at the onset (results from the PERNO study – project of Emilia Romagna Region on Neuro-Oncology). *Epilepsia* 54, 86–91. doi:10.1111/EPL.12314
- Minniti, G., Lombardi, G., and Paolini, S. (2019). Glioblastoma in elderly patients: Current management and future perspectives. *Cancers* 11, E336. doi:10.3390/CANCERS11030336
- Mitchell, A. J., Chan, M., Bhatti, H., Halton, M., Grassi, L., Johansen, C., et al. (2011). Prevalence of depression, anxiety, and adjustment disorder in oncological, haematological, and palliative-care settings: A meta-analysis of 94 interview-based studies. *Lancet. Oncol.* 12, 160–174. doi:10.1016/S1470-2045(11)70002-X
- Mo, F., Meletti, S., Belcastro, V., Quadri, S., Napolitano, M., Bello, L., et al. (2022). Lacosamide in monotherapy in BTRE (brain tumor-related epilepsy): Results from an Italian multicenter retrospective study. *J. Neurooncol.* 157, 551–559. doi:10.1007/S11060-022-03998-6
- Newton, H. B., Goldlust, S. A., and Pearl, D. (2006). Retrospective analysis of the efficacy and tolerability of levetiracetam in brain tumor patients. *J. Neurooncol.* 78, 99–102. doi:10.1007/s11060-005-9070-4
- Niespodziany, I., Rigo, J. M., Moonen, G., Matagne, A., Klitgaard, H., and Wolff, C. (2017). Brivaracetam does not modulate ionotropic channels activated by glutamate, γ -aminobutyric acid, and glycine in hippocampal neurons. *Epilepsia* 58, e157–e161. doi:10.1111/epi.13890
- Pallud, J., Audureau, E., Blonski, M., Sanai, N., Bauchet, L., Fontaine, D., et al. (2014). Epileptic seizures in diffuse low-grade gliomas in adults. *Brain* 137, 449–462. doi:10.1093/BRAIN/AWT345
- Pallud, J., Huberfeld, G., Dezamis, E., Peeters, S., Moiraghi, A., Gavaret, M., et al. (2021). Effect of levetiracetam use duration on overall survival of isocitrate dehydrogenase wild-type glioblastoma in adults. *Neurology* 98, e125–e140. doi:10.1212/WNL.00000000000013005
- Perucca, E., and Tomson, T. (2011). The pharmacological treatment of epilepsy in adults. *Lancet. Neurol.* 10, 446–456. doi:10.1016/S1474-4422(11)70047-3
- Pourzitaki, C., Tsaousi, G., Apostolidou, E., Karakoulas, K., Kouvelas, D., and Amaniti, E. (2016). Efficacy and safety of prophylactic levetiracetam in supratentorial brain tumour surgery: A systematic review and meta-analysis. *Br. J. Clin. Pharmacol.* 82, 315–325. doi:10.1111/bcp.12926
- Rizzo, A., Donzelli, S., Girgenti, V., Sacconi, A., Vasco, C., Salmaggi, A., et al. (2017). *In vitro* antineoplastic effects of brivaracetam and lacosamide on human glioma cells. *J. Exp. Clin. Cancer Res.* 36, 76. doi:10.1186/S13046-017-0546-9
- Rocamora, R., Álvarez, I., Chavarría, B., and Principe, A. (2020). Perampanel effect on sleep architecture in patients with epilepsy. *Seizure* 76, 137–142. doi:10.1016/J.SEIZURE.2020.01.021
- Rosati, A., Buttolo, L., Stefani, R., Todeschini, A., Cenato, M., and Padovani, A. (2010). Efficacy and safety of levetiracetam in patients with glioma: A clinical prospective study. *Arch. Neurol.* 67, 343–346. doi:10.1001/ARCHNEUROL.2009.335
- Rossetti, A. O., Jeckelmann, S., Novy, J., Roth, P., Weller, M., and Stupp, R. (2014). Levetiracetam and pregabalin for antiepileptic monotherapy in patients with primary brain tumors. A phase II randomized study. *Neuro. Oncol.* 16, 584–588. doi:10.1093/NEUONC/NOT170
- Rudà, R., Bello, L., Duffau, H., and Soffietti, R. (2012). Seizures in low-grade gliomas: Natural history, pathogenesis, and outcome after treatments. *Neuro. Oncol.* 14 (14), iv55–iv64. doi:10.1093/NEUONC/NOS199
- Rudà, R., Houillier, C., Maschio, M., Reijneveld, J. C., Hellot, S., De Backer, M., et al. (2020). Effectiveness and tolerability of lacosamide as add-on therapy in patients with brain tumor-related epilepsy: Results from a prospective, noninterventional study in European clinical practice (VIBES). *Epilepsia* 61, 647–656. doi:10.1111/epi.16486
- Rudà, R., Pellerino, A., Franchino, F., Bertolotti, C., Bruno, F., Mo, F., et al. (2018). Lacosamide in patients with gliomas and uncontrolled seizures: Results from an observational study. *J. Neurooncol.* 136, 105–114. doi:10.1007/s11060-017-2628-0
- Salmaggi, A., Corno, C., Maschio, M., Donzelli, S., D'urso, A., Perego, P., et al. (2021). Synergistic effect of perampanel and temozolomide in human glioma cell lines. *J. Pers. Med.* 390 (11), 390. doi:10.3390/JPM11050390
- Sánchez-Villalobos, J. M., Aledo-Serrano, Á., Serna-Berna, A., Salinas-Ramos, J., Martínez-Alonso, E., Pérez-Vicente, J. A., et al. (2021a). Antiseizure medication for brain metastasis-related epilepsy: Findings of optimal choice from a retrospective cohort. *Epilepsy Res.* 178, 106812. doi:10.1016/j.eplepsyres.2021.106812
- Sánchez-Villalobos, J. M., Serna-Berna, A., Salinas-Ramos, J., Escolar-Pérez, P. P., Martínez-Alonso, E., Achel, D. G., et al. (2021b). Volumetric modulated arc radiosurgery for brain metastases from breast cancer: A single-center study. *Colomb. Med.* 52, e2004567. doi:10.25100/cm.v52i3.4567
- Sánchez-Villalobos, J. M., Villegas-Martínez, I., and Pérez-Vicente, J. A. (2018). A well-tolerated and effective antiepileptic drug for patients with myasthenia gravis at last? *Clin. Neuropharmacol.* 41, 80–81. doi:10.1097/WNF.0000000000000267
- Santamarina, E., Parejo Carbonell, B., Sala, J., Gutiérrez-Viedma, Á., Miró, J., Asensio, M., et al. (2019). Use of intravenous brivaracetam in status epilepticus: A multicenter registry. *Epilepsia* 60, 1593–1601. doi:10.1111/EPI.16094
- Saria, M. G., Corle, C., Hu, J., Rudnick, J. D., Phuphanich, S., Mrugala, M. M., et al. (2013). Retrospective analysis of the tolerability and activity of lacosamide in patients with brain tumors: Clinical article. *J. Neurosurg.* 118, 1183–1187. doi:10.3171/2013.1.JNS12397
- Seo, J. G., Cho, Y. W., Kim, K. T., Kim, D. W., Yang, K. I., Lee, S. T., et al. (2020). Pharmacological treatment of epilepsy in elderly patients. *J. Clin. Neurol.* 16, 556–561. doi:10.3988/JCN.2020.16.4.556
- Simó, M., Velasco, R., Graus, F., Verger, E., Gil, M., Pineda, E., et al. (2012). Impact of antiepileptic drugs on thrombocytopenia in glioblastoma patients treated with standard chemoradiotherapy. *J. Neurooncol.* 108, 451–458. doi:10.1007/S11060-012-0836-1
- Singh, R., Stoltzfus, K. C., Chen, H., Louie, A. V., Lehrer, E. J., Horn, S. R., et al. (2020). Epidemiology of synchronous brain metastases. *Neurooncol. Adv.* 2, vdaa041–10. doi:10.1093/NOAJNL/VDAA041
- Smith, H. R. (2015). Depression in cancer patients: Pathogenesis, implications and treatment (Review). *Oncol. Lett.* 9, 1509–1514. doi:10.3892/ol.2015.2944
- Solomons, M. R., Jaunmuktane, Z., Weil, R. S., El-Hassan, T., Brandner, S., and Rees, J. H. (2020). Seizure outcomes and survival in adult low-grade glioma over 11 years: Living longer and better. *Neurooncol. Pract.* 7, 196–201. doi:10.1093/NOP/NPZ056
- Stöhr, T., Krause, E., and Selve, N. (2006). Lacosamide displays potent antinociceptive effects in animal models for inflammatory pain. *Eur. J. Pain* 10, 241–249. doi:10.1016/j.ejpain.2005.04.002

- Strzelczyk, A., Zöllner, J. P., Willems, L. M., Jost, J., Paule, E., Schubert-Bast, S., et al. (2017). Lacosamide in status epilepticus: Systematic review of current evidence. *Epilepsia* 58, 933–950. doi:10.1111/epi.13716
- Thelengana, A., Shukla, G., Srivastava, A., Singh, M. B., Gupta, A., Rajan, R., et al. (2019). Cognitive, behavioural and sleep-related adverse effects on introduction of levetiracetam versus oxcarbazepine for epilepsy. *Epilepsy Res.* 150, 58–65. doi:10.1016/j.eplesyres.2019.01.004
- Tomson, T., Battino, D., Bromley, R., Kochen, S., Meador, K., Pennell, P., et al. (2019). Executive summary: Management of epilepsy in pregnancy: A report from the international league against epilepsy task force on women and pregnancy. *Epilepsia* 00, 2343–2345. doi:10.1111/epi.16395
- Usery, J. B., Michael, L. M., Sills, A. K., and Finch, C. K. (2010). A prospective evaluation and literature review of levetiracetam use in patients with brain tumors and seizures. *J. Neurooncol.* 99, 251–260. doi:10.1007/S11060-010-0126-8
- Van Breemen, M. S. M., Rijsman, R. M., Taphoorn, M. J. B., Walchenbach, R., Zwinkels, H., and Vecht, C. J. (2009). Efficacy of anti-epileptic drugs in patients with gliomas and seizures. *J. Neurol.* 256, 1519–1526. doi:10.1007/S00415-009-5156-9
- van Breemen, M. S. M., Wilms, E. B., and Vecht, C. J. (2007). Epilepsy in patients with brain tumours: Epidemiology, mechanisms, and management. *Lancet. Neurol.* 6, 421–430. doi:10.1016/S1474-4422(07)70103-5
- Vecht, C., Duran-Peña, A., Houillier, C., Durand, T., Capelle, L., and Huberfeld, G. (2017). Seizure response to perampanel in drug-resistant epilepsy with gliomas: Early observations. *J. Neurooncol.* 133, 603–607. doi:10.1007/S11060-017-2473-1
- Villanueva, V., López-González, F. J., Mauri, J. A., Rodríguez-Uranga, J., Olivé-Gadea, M., Montoya, J., et al. (2019). BRIVA-LIFE-A multicenter retrospective study of the long-term use of brivaracetam in clinical practice. *Acta Neurol. Scand.* 139, 360–368. doi:10.1111/ane.13059
- Villanueva, V., Saiz-Diaz, R., Toledo, M., Piera, A., Mauri, J. A., Rodríguez-Uranga, J. J., et al. (2016). NEOPASM study: Real-life use of lacosamide in patients with brain tumor-related epilepsy. *Epilepsy Behav.* 65, 25–32. doi:10.1016/j.yebeh.2016.09.033
- Wagner, G., Eb, W., Van, D., and ChJ, V. (2003). Levetiracetam: Preliminary experience in patients with primary brain tumours. *Seizure* 12, 585. doi:10.1016/S1059-1311(03)00096-7
- Warnke, P. C., Berlis, A., Weyerbrock, A., and Ostertag, C. B. (1997). Significant reduction of seizure incidence and increase of benzodiazepine receptor density after interstitial radiosurgery in low-grade gliomas. *Acta Neurochir. Suppl.* 68, 90–92. doi:10.1007/978-3-7091-6513-3_17
- Weintraub, D., Buchsbaum, R., Resor, S. R., and Hirsch, L. J. (2007). Psychiatric and behavioral side effects of the newer antiepileptic drugs in adults with epilepsy. *Epilepsy Behav.* 10, 105–110. doi:10.1016/J.YEBEH.2006.08.008
- Weller, M., Gorlia, T., Cairncross, J. G., Van Den Bent, M. J., Mason, W., Belanger, K., et al. (2011). Prolonged survival with valproic acid use in the EORTC/NCIC temozolomide trial for glioblastoma. *Neurology* 77, 1156–1164. doi:10.1212/WNL.0B013E31822F02E1
- Wick, W., Menn, O., Meisner, C., Steinbach, J., Hermisson, M., Tatagiba, M., et al. (2005). Pharmacotherapy of epileptic seizures in glioma patients: Who, when, why and how long? *Onkologie* 28, 391–396. doi:10.1159/000086375
- Wirsching, H. G., Morel, C., Gmür, C., Neidert, M. C., Baumann, C. R., Valavanis, A., et al. (2016). Predicting outcome of epilepsy after meningioma resection. *Neuro. Oncol.* 18, 1002–1010. doi:10.1093/NEUONC/NOV303
- Wolpert, F., Lareida, A., Terziev, R., Grossenbacher, B., Neidert, M. C., Roth, P., et al. (2020). Risk factors for the development of epilepsy in patients with brain metastases. *Neuro. Oncol.* 22, 718–728. doi:10.1093/NEUONC/NOZ172
- Wright, C., Downing, J., Mungall, D., Khan, O., Williams, A., Fonkem, E., et al. (2013). Clinical pharmacology and pharmacokinetics of levetiracetam. *Front. Neurol.* 4, 192–196. doi:10.3389/fneur.2013.00192
- You, G., Sha, Z. Y., Yan, W., Zhang, W., Wang, Y. Z., Li, S. W., et al. (2012). Seizure characteristics and outcomes in 508 Chinese adult patients undergoing primary resection of low-grade gliomas: A clinicopathological study. *Neuro. Oncol.* 14, 230–241. doi:10.1093/NEUONC/NOR205
- Yuan, Y., Xiang, W., Yanhui, L., Ruofei, L., Shuang, L., Yingjun, F., et al. (2013). Ki-67 overexpression in WHO grade II gliomas is associated with poor postoperative seizure control. *Seizure* 22, 877–881. doi:10.1016/J.SEIZURE.2013.08.004
- Zaatreh, M. M., Firlik, K. S., Spencer, D. D., and Spencer, S. S. (2003). Temporal lobe tumoral epilepsy: Characteristics and predictors of surgical outcome. *Neurology* 61, 636–641. doi:10.1212/01.WNL.0000079374.78589.1B
- Zaatreh, M. M., Spencer, D. D., Thompson, J. L., Blumenfeld, H., Novotny, E. J., Mattson, R. H., et al. (2002). Frontal lobe tumoral epilepsy: Clinical, neurophysiologic features and predictors of surgical outcome. *Epilepsia* 43, 727–733. doi:10.1046/J.1528-1157.2002.39501.X
- Zoccarato, M., Basile, A. M., Padovan, M., Caccese, M., Zagonel, V., and Lombardi, G. (2021). Eslicarbazepine in patients with brain tumor-related epilepsy: A single-center experience. *Int. J. Neurosci.* 131, 879–884. doi:10.1080/00207454.2020.1759590